OrthoK

THE COMPLETE GUIDE TO ORTHOKERATOLOGY SUCCESS IN MYOPIA CONTROL

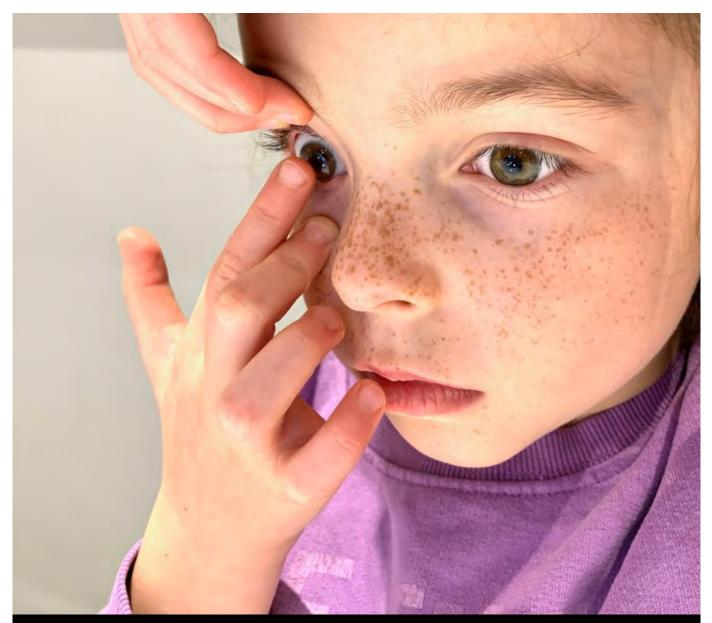



This eResource is brought to you by

Review MYGPIA MANAGEMENT

An easy way to get more kids the myopia treatment they need

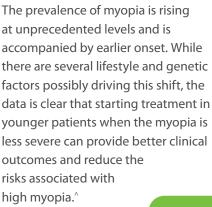

Paradoxically, explaining to a parent why their child, who isn't even complaining about their vision, needs to start treatment instead of just wearing eyeglasses can be challenging. On top of that challenge is explaining to parents that most treatment options designed to slow myopia progression such as soft multifocal contacts, atropine drops and orthokeratology are rarely, if ever, covered by insurance — despite the clinical nature of the condition and potential medical risks if left untreated. Out-of-pocket costs can

easily reach into the thousands and can certainly be a barrier to care — especially in today's current economic climate.

Dr. Gary Gerber, the co-founder of Treehouse Eyes,[®] has found success in presenting fees to parents in simple, easy to understand terms that may relate to other aspects of their lives. "We use orthodontia as an analogue that

50% of the global population is projected to have myopia by 2050 and 20% of this group will have high myopia.[†] many of these same kids are already undergoing. Parents are accustomed to monthly payments for services and are appreciative of the ability to pursue myopia treatment while staying within their budget."

Being able to use the CareCredit card and pay over time with promotional financing may help families handle these high costs and enable them to move forward immediately with an effective treatment plan. For families who do not yet have a CareCredit card, the application process has never been easier. By accessing an enrolled provider's custom link from their own



device, they may quickly see if they prequalify with no impact to their credit bureau score. They may then continue to apply and, if approved, use their account that same day. The entire process is private, secure and takes just a few minutes. It is an easy way to help more patients get the care they need. Learn more.



To learn how to optimize CareCredit in your practice, call 800.859.9975 (press 1, then 6).

Not yet enrolled? Call 866.853.8432 or <u>click here</u> to get started today.



+ Global Prevalence of Myopia and High Myopia and Temporal Trends from 2000-2050.







Orthok THE COMPLETE GUIDE TO ORTHOKERATOLOGY SUCCESS IN MYOPIA CONTROL

TABLE OF CONTENTS

02 Introduction

By Michael J. Lipson, OD, FAAO, FSLS, and Jennifer S. Harthan, OD, FAAO, FSLS

06 The History of **Orthokeratology: How** Far Have We Come?

> By Craig W. Norman, FCLSA, and Patrick J. Caroline, FAAO

12 Indications for **Orthokeratology Wear**

By Leah Johnson, OD, FAAO, FSLS

- 16 Getting Started with Pediatric Orthokeratology By Maria Liu, OD, PhD, MPH, MBA, FAAO
- 22 Orthokeratology Designs for Myopia Management By Andrew D. Pucker, OD, PhD, FAAO, FSLS. FBCLA

26 Orthokeratology: Scheduling Patients for Success

By Nick Despotidis, OD, FAAO, FCOVD, FAAOMC

30 The Orthokeratology **Process from Start** to Finish

By Michael J. Lipson, OD, FAAO, FSLS, and Jennifer S. Harthan, OD, FAAO, FSLS

34 Effective Communication for Laboratory Consultation By Bruce Morgan, OD, FAAO, and

Bethany Peebles, FAAO, ABOC, NCI F-AC

37 Orthokeratology Patient Management and Follow-Up

By Stephanie Ramdass, OD, MS, MBA, FAAO, FSLS

42 Managing Orthokeratology Complications By Stephanie Fromstein, OD, and Bruce Koffler, MD

48 Combination Therapy: Orthokeratology + **Low-Dose Atropine**

By Monica Jong, PhD, BOptom



51 Managing the Business of Orthokeratology By Azinda Morrow, OD, FAAO

55 Resources: Everything You Need to Know About Orthokeratology

By Jennifer S. Harthan, OD, FAAO, FSLS, and Michael J. Lipson, OD, FAAO, FSLS

62 Professional Organizations

CHIEF MEDICAL EDITOR

Dwight Akerman, OD, MBA, FAAO, FBCLA, FIACLE

PROFESSIONAL EDITOR

Michael J. Lipson, OD, FAAO, FSLS

PROFESSIONAL EDITOR

Jennifer S. Harthan, OD, FAAO, FSLS

EDITOR-IN-CHIEF John Sailer

MANAGING EDITOR Kristen Dalli

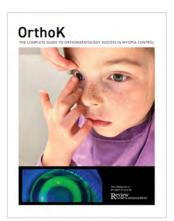

Introduction to the Complete Guide to Orthokeratology

By Michael J. Lipson, OD, FAAO, FSLS, and Jennifer Harthan, OD, FAAO, FSLS

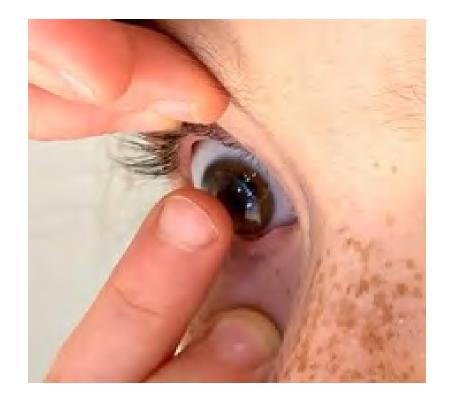

Myopic children undergoing OrthoK have 37-63% less axial elongation than those wearing spectacles or daytime contact lenses.

rthokeratology (OrthoK) has emerged as one of the leading treatments available for managing progressive myopia and axial elongation in children.^{1,2} For eye care professionals (ECPs), staying on top of the latest lens designs, clinical research, and patient management standards is critical to providing the most comprehensive care to children with myopia. In this extensive eResource, we bring together leading experts in the field of OrthoK to provide ECPs with in-depth information on all aspects of the prescribing and management of OrthoK.

By all definitions, myopia is truly a

We bring together leading experts in the field of OrthoK to provide ECPs with in-depth information on all aspects of the prescribing and management of OrthoK.

pandemic and is filled with complexity. Numerous factors influence the risk of developing myopia, including the age of onset, degree of myopia, and rate of progression. Long-term vision-threatening complications of myopia, such as cataracts, primary open-angle glaucoma, retinal detachments, myopic maculopathy, and choroidal neovascular membranes are associated with high axial length.³⁻⁶ The higher the degree of myopia and axial length, the greater the risk of these conditions.

To reduce the risk of developing those complications, efforts to minimize axial elongation are necessary for our myopic pediatric patients. Currently, we are not able to prevent myopia or completely halt progression. However, numerous studies and clinical experience show that we can prescribe interventions that significantly slow the rate of myopia progression. OrthoK is certainly one intervention that has been shown to slow axial elongation.

Since receiving FDA indication for temporarily correcting refractive error in 2002, OrthoK has been prescribed for children and adults as an alternative to glasses, daytime contact lenses, and refractive surgery. Over time, clinicians observed that myopic children using OrthoK were not progressing in myopia like those wearing other types of correction.7,8 Extensive study of this effect has shown myopic children undergoing OrthoK have 37-63% less axial elongation than those wearing spectacles or daytime contact lenses.9,10 The mechanism by which this occurs is thought to be by introducing relative peripheral myopic defocus created by the optical changes induced by the mid-peripheral ring of steepening seen on corneal topography. Questions exist about whether this is the precise mechanism, and, in addition, if there may be other



ONE SIZE DOES NOT FIT ALL!

77% of Doctors prescribe more than one Ortho-K lens*

CooperVision Specialty EyeCare

The World's Largest Portfolio of Ortho-K Lenses.



Broad Ortho-K Portfolio Lens designs to match your patient's needs



Lens Customization From standard to advanced customization





Technology-Assisted Fitting Paragon CRT® Mobile App, Online Calculators











SECOK1SIZE 4/22

mechanisms involved. However, there is no question that OrthoK does slow axial elongation. Therefore, ECPs need to learn about OrthoK.

In this educational effort, topics addressed include: implementing OrthoK into practice, equipment and procedures, determination of OrthoK candidacy, fitting and problem solving, and patient and practice management. The perspectives shared by this outstanding group of experts from their unique experiences will provide insight into how to begin prescribing and managing OrthoK or how to enhance your existing OrthoK practice.

Practicing OrthoK can provide so many personal and professional rewards. We hope you enjoy this educational effort and find it a valuable reference source for information on the growing field of orthokeratology.



DR. MICHAEL LIPSON is recently retired from his position as an optometrist/associate professor at The University of Michigan, department of Ophthalmology and Visual Science. His clinical practice involves specialty contact lenses: OrthoK, keratoconus, post-corneal transplant, post-refractive surgery, and severe dry eye patients. He has published peer-reviewed clinical research studies on OrthoK, vision-related quality of life, myopia management and new lens designs. He lectures nationally and internationally on those same topics. Dr. Lipson developed a validated questionnaire to assess vision-related

quality of life for all types of vision correction, including OrthoK. He has authored chapters in textbooks on OrthoK, scleral lenses, and general contact lens topics. Dr. Lipson is the author of the book *Contemporary OrthoKeratology*. He also is a reviewer for a number of highly respected peer-reviewed journals in the ophthalmic community. He is a consultant to the specialty contact lens industry, emphasizing OrthoK education. He is on the GPLI Advisory Board, served as Vice-President of the Scleral Lens Education Society, and served on the Scleral Lens Education Society Board for many years.



JENNIFER S. HARTHAN, OD, FAAO, FSLS, is a graduate of the Illinois College of Optometry (ICO). After completing a Residency in Cornea and Contact Lenses at ICO, she became a full-time faculty member. Dr. Harthan is a Professor at ICO and Chief of the Cornea and Contact Lens Center for Clinical Excellence at the Illinois Eye Institute. Dr. Harthan is a Fellow of the American Academy of Optometry, Scleral Lens Education Society, and serves on the advisory boards for the International Keratoconus Academy and the GPLI. Dr. Harthan is a founding member of the SCOPE (Scleral Lenses in Current Ophthalmic

Practice Evaluation) research team. Dr. Harthan is the 2022 recipient of the Dr. Edward S. Bennett GPLI Educator of the Year award. She has numerous publications on the topics of complex contact lens fits and anterior segment disease. Dr. Harthan is actively involved in ocular surface disease and contact lens research and lectures on these topics at national meetings.

- 1 Vincent SJ, Cho P, Chan KY, et al. <u>CLEAR- Orthokeratology</u>. Cont Len Ant Eye. 2021;44:240-269.
- 2 Gifford KL, Richdale K, Kang P, et al. IMI Clinical Management Guidelines Report. Invest Ophthalmol Vis Sci 2019;60. M184-M204.
- 3 Jonas JB, Ang M, Cho P, et al. IMI Prevention of Myopia and Its Progression. Invest Ophthalmol Vis Sci. 2021;62:6.
- 4 Walline JJ. Myopia Control: A Review. Eye Cont Lens 2016;42:3-8.
- 5 Saw SM, Gazzard G, Shih-Yen EC, Chua WH. Myopia and Associated Pathological Complications. Ophthalmic Physiol Opt 2005;25:381-91.
- 6 Pan CW, Cheng CY, Saw SM, et al. Myopia And Age-Related Cataract: A Systematic Review And Meta-Analysis. Am J Ophthalmol 2013;156:1021-33 e1.
- 7 Walline JJ, Jones LA, Sinnott LT. Corneal Reshaping and Myopia Progression. Br J Ophthalmol 2009;93:1181-1185.
- 8 Cho P, Cheung SW, Edwards M. The Longitudinal Orthokeratology Research In Children (LORIC) in Hong Kong: a Pilot Study On Refractive Changes And Myopic Control. Curr Eye Res 2005;30:71-80.
- 9 WallineJJ, LindsleyKB, VedulaSS, et al. Interventions to Slow Progression Of Myopia In Children. Cochrane Database of Systematic Reviews 2020, Issue 1. Art. No.: CD004916.

10 Bullimore MA, Johnson LA. Overnight Orthokeratology. Cont Lens Ant Eye. 2020;43:322-332.







more myopia management patients to your practice!

CooperVision Specialty EyeCare

Exclusive Marketing and Practice Management Resources



ONLINE DOCTOR LOCATOR

Our exclusive locator drives hundreds of patients to myopia managements practices



MARKETING MATERIALS & SOCIAL MEDIA

Mom-tested resources to generate interest & gain new patients



PRACTICE MANAGEMENT

Individual & group mentorship to seamlessly integrate Ortho-K into your practice

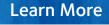





BY GP Specialists





SECOKWELCOME 4/22

*OrthoTool is not FDA approved

The History of Orthokeratology: How Far Have We Come?

By Craig W. Norman, FCLSA, and Patrick J. Caroline, FAAO

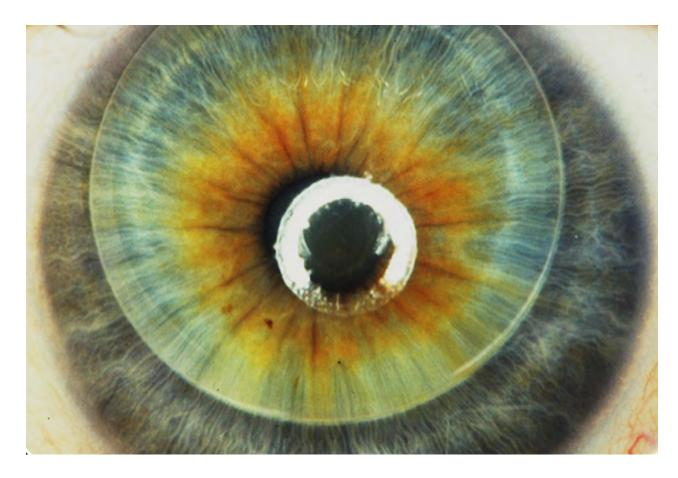

Orthokeratology has become a sophisticated fitting process that includes highly permeable lens materials, spherical and toric designs, and serial mapping of the corneal surface to note the amount and location of changes made to the cornea.

t's 2022, and eye care practitioners worldwide are prescribing myopia management interventions to reduce myopia progression in children and teenagers.

In most professional circles, myopia is no longer viewed as simply a refractive error but as a precursor to changes in axial length that potentially may result in debilitating visual loss.

Myopia management has many paths, including orthokeratology (OrthoK), soft lens multifocals, pharmaceuticals, and innovative spectacle lenses. OrthoK is the process of reshaping the cornea to temporarily reduce refractive error. There are scores of OrthoK lens designs marketed across the globe, including from three of the top four soft lens companies. Their use is taught in all academic institutions to optometrists (and many ophthalmologists) in training. It has become a sophisticated fitting process that includes highly permeable lens materials, spherical and toric designs, and serial mapping of the corneal surface to note the amount and location of changes made to the cornea – all aiding to provide predictable outcomes with few complications.

The path that OrthoK has taken to come to its current state is an exciting journey with many twists and turns. There were early attempts to reduce corneal curvature, including the ancient Chinese use of sandbags on the eyes at night to flatten the cornea. A novel invention created by Dr. J. Bell in 1850 was an eye cup with a spring-mounted plunger to pound the cornea flat through the closed eye. These early attempts to flatten the cornea had limited (if any) traction and have nothing in common with what we know today as OrthoK.

Early Design Development

By the mid-20th century, the understanding of the physiology of the eye had been well established, particularly related to the need for oxygenating the cornea. This period was also the beginning of the transition from large diameter sclerals to corneal lenses. Coinciding with this, after World War II, polymethylmethacrylate (PMMA) became the material of choice for contact lenses. While PMMA provided excellent optics and machining capabilities, its non-permeable nature caused corneal edema, resulting in steepening of the corneal curvature. Additionally, if these lenses were inadvertently fitted too flat, the cornea was reshaped, and patients were noting that they were seeing better without their eyeglasses than ever before.

From these observations, interest in the discipline of the planned reshaping of the cornea began to generate more scientific interest. George Jessen (co-founder of Wesley-Jessen Corporation) described a process he called "orthofocus" at a watershed 1962 contact lens specialists conference in Chicago.¹ Part of his description was that the base curve (BOZR) of his design would be fitted flatter than the flat keratometry (K) reading by an amount equal to the amount of myopia targeted for the temporary reduction, which went on to be known as the Jessen Factor. At the same conference, his business partner, Newton Wesley, proposed that much research needed to be done,

George Jessen (cofounder of Wesley-Jessen Corporation) described a process he called "orthofocus" at a watershed 1962 contact lens specialists conference in Chicago.

while also suggesting that "orthokeratology"² was better terminology to be used. Although there have been many attempts to use another branding for this category, the term remains in place today around the world. The lens designs used at this time, and for many years to come, were standard spherical lenses worn during daytime hours and fit by either using the Jessen method or by employing a series of progressively flatter lenses to alter the corneal shape.

The following two decades widened the interest as early adopters of OrthoK began to publish their works, i.e., May and Grant,^{3,4} Nolan,⁵ Freeman,^{6,7} Kerns,^{8,9} Polse, et al.,¹⁰ and Coon.¹¹ Although there was individual variability and poor predictability, these early adopters demonstrated a modest temporary reduction in myopia (approximately 1.00D to 1.50D). Additionally, unwanted induced astigmatism often was present due to poor lens centration. An example of lens designs from this time is in Figure 1. A patient with -1.50D correction would be fitted 1.50D flatter than the flattest K. The fluorescein pattern shows this flat fit with central bearing and excessive edge lift, demonstrating an unstable fitting relationship and accompanying decentration. The tear profile demonstrates the fitting relationship as well.

Beyond Keratometry

Until this time, contact lens fitting of all types, including OrthoK, was primarily based on manual keratometry and spectacle refraction. This began to change in the late 1970s when along with others, Sami El Hage, OD, PhD, described the use of "Photokeratoscopy and Controlled Keratoreformation" (CKR),¹² his term for OrthoK. Topography provided the ability to graphically document the curvature of the cornea both as a baseline and post-fit to compare the impact of the OrthoK fit. (Figure 2)

This technique provided graphical documentation of the impact of contact lens wear by comparing baseline and post-fit images and would go on to become standard of care in years to come.

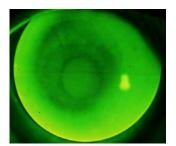

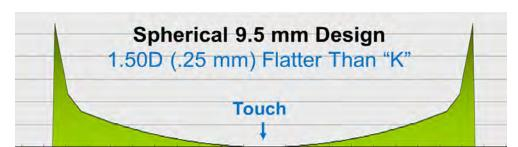

Figure 1: Fluorescein pattern and tear film profile of early spherical OrthoK design



Figure 2: Pre-fit and post-fit topography of flat fitting spherical rigid lens with superior decentration

Reverse Geometry

Al Fontana described a "One-Piece Recessed Optic Design," where the lens had a posterior optic zone of 6.00mm and fitted 1.00D flatter than the flattest K measurement, while the lens periphery was fit on K. (Figure 3) Although this appears to be a reverse

Stuart Grant proposed what he termed "night therapy and retention" as a means of correction for patients who desired freedom from spectacles and contact lenses during the day.

geometry lens by description, it isn't. Sophisticated CNC lathing technology to produce this design was not yet commercially available.

In the late 1980s, Richard Wlodyga provided a more detailed description (Figure 4) by designing a lens with a flat base curve radius (BOZR), a reverse curve radius \geq 1.00D steeper than the base curve, and a 3.00D steeper secondary curve to control centration. Wlodyga's three-curve design was interesting, but he could not get it accurately fabricated like Fontana before him. He reached out to Nick Stoyan from Contex Labs. Their association resulted in a commercially viable product – a 9.6mm lens, 6.0mm OZ, with an aspheric peripheral curve 0.50mm wide, and the introduction of a "reverse curve" that tied these curves together. Ultimately, Stoyan patented this design technology.

The Contex lens-fitting philosophy was based on keratometry readings. The initial lens was fitted 1.50D flatter than the flattest K reading, then employing increasingly flatter lenses until the targeted endpoint was achieved. This system was termed "accelerated orthokeratology."

El Hage also used his topography expertise to aid in the design and fitting of his three-zone CKR lens. Other inventors soon followed. Tom Reim improved upon the reverse zone, and John Mountford employed a tangent periphery rather than alignment curves. At the same time, Roger Tabb, Al Blackburn, John Reinhart, Jim Reeves, George Glady, and Jim Edwards also made additional improvements.

In the early 2000s, numerous design and manufacturing patents related to Corneal Refractive Therapy (CRT) were filed by Jerry Legerton and Bill Meyers. They changed the reverse curve construction to that of a sigmoid curve to alter the sagittal height of the lens.

The Last Three Decades

Daytime wear of OrthoK was recommended well into the 1990s. Stuart Grant proposed what he termed "night therapy and retention"¹³ as a means of correction for patients who desired freedom from spectacles and contact lenses during the day. He further suggested that this would be convenient, requiring minimal adaptation, as the lens was worn only during sleep. The eyelid pressure from closed eyes would increase effectiveness while possibly retarding myopic progression.

Soft contact lens manufacturers long were enamored with the possibility of extended wear, which led GP material manufacturers to explore this as well. In 2002, the FDA approved Menicon Z gas permeable contact lenses for 30-day continuous wear. Polymer Technology received FDA premarket approval (PMA) for overnight wear of the Boston Equalens II in 2003. Paragon's HDS materials (60 and 100) received FDA premarket approval for overnight wear in 2002.

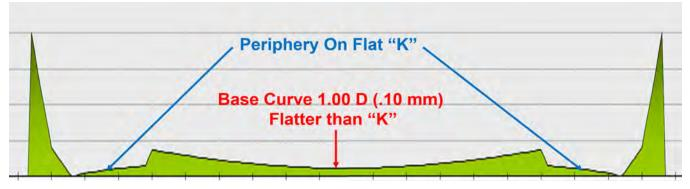

Figure 3: Fontana One-Piece Recessed Optic Design Tear Profile (Caroline)



Figure 4: Wlodyga three-curve design (Caroline)

OrthoK fitters embraced Grant's suggestion of overnight wear, and when combined with higher Dk lens materials, this ushered in the era of overnight OrthoK.

As interest increased in OrthoK, eye care practitioners needed a place to share their clinical findings with their peers. The National Eye Research Foundation (NERF) had attracted like-minded ECPs to periodic meetings for years. The Global Orthokeratology Symposium (GOS) held its inaugural meeting in the summer of 2002. Over 350 practitioners from 30 countries and approximately 20 exhibitors were in attendance. The meeting was held in Toronto, Ontario, Canada, because OrthoK was not an FDA-approved category in the U.S. at that time. Additionally, the meeting organizers were interested in gaining insight from Asian participants during a time when their travel to the U.S. was more restricted.

Among the many highlights of the conference was a session where the

The Global Orthokeratology Symposium held its inaugural meeting in the summer of 2002.

different country attendees met among themselves to discuss the formation of their own OrthoK associations, which many did in the U.S. and internationally. The GOS conference was held annually over the next few years before morphing into what is now the Global Specialty Lens Symposium (GSLS). In an oddity reminiscent of today, the 2003 GOS was canceled due to the SARS outbreak, where citizens of countries outside of Canada were temporarily not allowed to travel into the country.

Regulatory Approvals

In January 2002, Paragon Sciences received FDA panel approval for overnight corneal reshaping with the Paragon CRT Lens for patients with myopia between -0.50D to -6.00D and astigmatism up to 1.75D. Ultimately, it had no age restrictions, which would become quite valuable in years to come. In June 2004, the panel approved the Bausch & Lomb Vision Shaping Treatment (VST) for overnight OrthoK using Boston Equalens II. Later that year, B&L received supplemental approval for OrthoK fitting using topography and software. The initial VST lens designs were the BE Retainer, Contex OK, DreamLens, and Euclid Emerald.

Interestingly, they were available only in red and yellow colors, which served a dual purpose. It allowed the patient to differentiate between the right and left lens easily. Additionally,

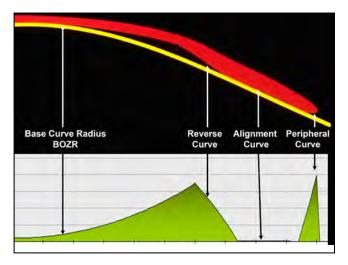

Figure 5: The construction of OrthoK designs continued to morph as innovators with four to five curves (or zones) attempted to improve fitting characteristics.

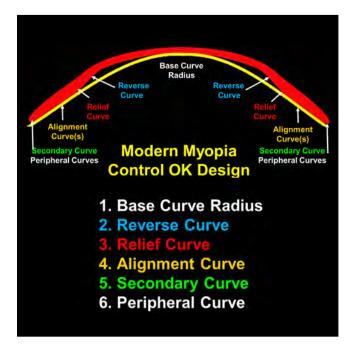

Figure 6a: Designs with five to six curves or zones and small optic zones may lead to even better overall fitting of OrthoK and expanded use in eye care practices around the globe.

it was a method of tracking the VST design use, as there was an agreement among the different patent holders to share royalties. Presently, there are a dozen different designs marketed under the VST approval.

The construction of OrthoK designs continued to morph as innovators with four to five curves (or zones) (Figure 5) attempted to improve fitting characteristics.

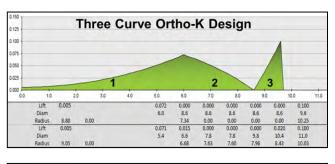



Figure 6b

The Orthokeratology Handbook

Roger Kame and Todd Winkler published *The Orthokeratology Handbook*¹⁴ in 1995, describing in detail the new accelerated OrthoK process and introduced the term "reverse geometry lenses." This resource did an excellent job of providing real-life case histories, including corneal topographies.

John Mountford et al. penned *Orthokeratology Principles and Practice*,¹⁵ in what remains today a valuable asset for the aspiring orthokeratologist, providing insight on fitting, lens design, baseline, and post-fit topography for the OrthoK candidate.

The science of OrthoK evolved as well. Swarbrick et al. described the corneal response to overnight OrthoK in numerous papers.^{16,17} Cho and the Hong Kong Polytechnic team studied myopia progression reduction with OrthoK,^{18,19} toric OrthoK designs,²⁰ the validity of the Jessen Factor,²¹ and more. Nichols et al. looked at the patient response in overnight OrthoK.²² Since the early 2000s, hundreds of peer-reviewed publications have been published on this topic, with scores of studies in progress. Most of the recent OrthoK publications emanate from Asia. These are often large-scale studies involving hundreds of wearers, as Asia, and China in particular, has seen the use of OrthoK for myopia control performed on millions of eyes.

New developments continue as empirical fitting has become refined, topography-based designs with software manipulation of parameters increase in popularity, and the use of asymmetrical back surfaces is more widely accepted. Designs with five to six curves or zones (Figures 6a and 6b) and small optic zones may lead to even better overall fitting of OrthoK and expanded use in eye care practices around the globe. •



CRAIG W. NORMAN is an adjunct faculty member at the Michigan College of Optometry's Vision Research Institute. He is co-curator of the Contact Lens Museum. He has received speaking honoraria or consulting fees from ABB Optical Group, Bausch Medical, Contamac, Euclid Systems, GPLI, Lentechs, Oculus USA, and Valley Contax.



PATRICK J. CAROLINE serves as Associate Professor at Pacific University College of Optometry in Forest Grove, Oregon. He is a Fellow member and Diplomat of the Cornea and Contact Lens Section of the American Academy of Optometry. For the past 30 years, he has served as a contributing editor for *Contact Lens Spectrum*. He has published over 360 papers on a wide range of contact lens topics and has lectured extensively throughout the world.

- 1 Jessen GN. Orthofocus techniques. Contacto 1962;6:200-4.
- 2 Nolan JA. Flashback: the first ortho-k meeting. Contacto 1995;38:9-1
- 3 May and Grant. Orthokeratology-control of refractive errors through contact lenses. J Am Optom Assoc, 42 (1971), pp. 1277-1283.
- 4 Grant, S.C. and May, C.H. Effects of corneal curvature change on the visual system. Contacto, 16, (2), 65-69 (1972).
- 5 Nolan, J.A. Orthokeratology with steep lenses. Contacto, 16, (3), 31-37 (1972)
- 6 Freeman 1978 Freeman, RA. Predicting stable changes in orthokeratology. Contact Lens Forum, 3, (1), 21-31 (1978).
- 7 Freeman, RA. Predicting stable changes in orthokeratology. Contact Lens Forum, 3, (1), 21-31 (1978).
- 8 Kerns, R.L. Research in orthokeratology. Part I: introduction and background.]. Am. Optom. Assoc., 47, 1047-1051 (1976).
- 9 Kerns, R.L. Research in orthokeratology. Part VIII: results, conclusions, and discussion of techniques. J. Am. Optom. Assoc., 49, 308-314 (1978).
- 10 Polse, K.A., Brand, RJ., Schwalbe, J.S., Vastine, D.W. and Kenner, R. J. <u>The Berkeley orthokeratology study. Part II: efficacy and duration</u>. Am. J. Optom. Physiol. Opt. 60, 187-195 (1983).
- 11 Coon, L.J. Orthokeratology: Part II: evaluating the Tabb method. Am. Optom. Assoc., 55, 409-418 (1984).
- 12 El Hage S. Photokeratoscopy and Controlled Keratoreformation. Paper presented at the International Symposium of Ophthalmological Optics; May 7–9, 1978; Tokyo, Japan
- 13 Grant, S. Orthokeratology night therapy and retention. Contacto, 35, (June), 30-33 (1995).
- 14 The Orthokeratology Handbook; D. Todd Winkler and Rodger T. Kame. ISBN 0 7506 9595 1 Published by Butterworth-Heinemann, 1995.
- 15 Orthokeratology: Principles and Practice: J. Mountford, D. Ruston, Trusit Dave. ISBN 978-0-7506-4007-7 Published by Butterworth-Heinemann, 2004
- 16 Swarbrick Helen, Wong G, O'Leary DJ. Corneal response to orthokeratology. Optom Vis Sci (1998) Nov;75(11):791-9.
- 17 Swarbrick Helen. Orthokeratology (corneal refractive therapy): what is it and how does it work? Eye Contact Lens. 2004 Oct;30(4)
- 18 Lui Wai-On, Edwards Marion, Cho Pauline. <u>Contact lenses in myopia reduction From orthofocus to accelerated orthokeratology</u>. Contact Lens & Anterior Eye (2000)
- 19 Cho Pauline, Cheung, Sin Wan, Edwards Marion. <u>The longitudinal orthokeratology research in children (LORIC) in Hong Kong: a pilot study on refractive changes and myopic control</u> Curr Eye Res (2005) Jan;30(1):71
- 20 Cheung Sin Wan, Cho Pauline, Chan, Ben. Astigmatic Changes in Orthokeratology. (2009). Optometry and Vision Science.
- 21 Chan Ben, Cho Pauline, Mountford, John. (2008). The validity of the Jessen formula in overnight orthokeratology: A retrospective study. Ophthalmic & physiological optics
- 22 Nichols JJ, Marsich MM, Nguyen M, Barr JT, Bullimore MA. Overnight orthokeratology. Optom Vis Sci. (2000) May;77(5):252-9

Indications for Orthokeratology Wear

By Leah Johnson, OD, FAAO, FSLS

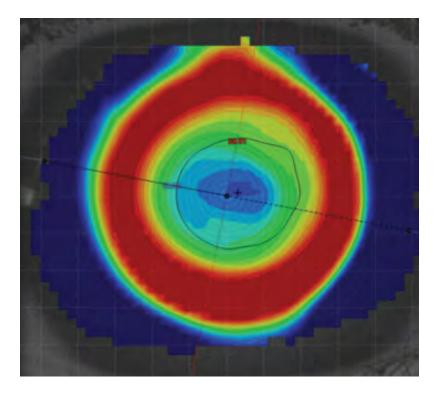

Figure 1: Topography image post-OrthoK treatment with non-uniform central flattening and paracentral steepening.

here are two aspects to consider when discussing the indication for orthokeratology (OrthoK): the regulatory aspect and the clinical aspect. In considering regulatory approval, OrthoK is approved in many countries worldwide for the temporary correction of myopia, in varying degrees of myopia and lower amounts of astigmatism. Currently, the maximum U.S. Food and Drug Administration (FDA) OrthoK approval is up to -6.00D of myopia and a maximum of 1.75D of astigmatism. Off-label refractive error correction includes hyperopia, presbyopia, and

higher amounts of myopia and astigmatism than approved. In considering the clinical aspect, OrthoK has increased in popularity for pediatric myopia.¹ More practitioners are prescribing overnight OrthoK as a treatment to reduce myopic progression and axial elongation in children instead of standard, single-vision correction.^{2,3}

Regulatory Approvals and Prescribing Trends

The FDA grants OrthoK contact lens approvals for the lens design and material together. The FDA gave the first daily wear 510(k) OrthoK approval in

1998 to Contex and the first overnight premarket approval (PMA) OrthoK approval in 2002 to Paragon Vision Sciences for the temporary reduction of myopia.^{4,5} Following this, the FDA granted additional overnight PMA OrthoK approvals to Euclid Systems Corporation and Bausch + Lomb in 2004. Menicon received PMA approval in 2019 for overnight OrthoK. In addition, many OrthoK lens designs have been added to these PMA approvals for overnight OrthoK wear as contact lens finishing laboratories manufacture the medical device. Timeline 1 summarizes the OrthoK trade names along with approved refractive error correction.

While many ECPs, researchers, and parents look at OrthoK as an effective modality to slow childhood myopia progression, the U.S. FDA has not approved any OrthoK lens for myopia control as of April 2022. The U.S. FDA considers myopia control equal to the slowing of myopia progression. Therefore, adding "myopia control" to OrthoK's current indication for use would be an indication change that would require safety and effectiveness data and a new FDA approval. To date, the only contact lens FDA approved for myopia control in the U.S. is a soft, daily disposable, dual-focus lens by CooperVision. CooperVision's MiSight 1 day contact lenses have seven years of safety and efficacy data to earn the indication for myopia control.^{6,7} At times in the eye care industry, the

U.S. ORTHOKERATOLOGY FDA APPROVALS

Original PMA approval year with associated device trade names, materials available, and refractive error approval range.

2002, PARAGON VISION SCIENCES²

Device Trade Name: Paragon CRT Approved Label Trade Names for Corneal Refractive Therapy:

- Paragon CRT, Paragon CRT 100, Paragon CRT Dual Axis. Paragon Z CRT, Paragon Z CRT Dual Axis
- RG-4
- Fargo
- iSee

Materials: Paflufocon D (Dk 101), Tisilfocon A (Dk 163)

Approval: 6.00D myopia, 1.75D astigmatism Modality: Overnight Wear

2004, EUCLID SYSTEMS CORPORATION

Device Trade Name: Euclid Systems Onhokeratology Contact Lenses for Overnight Wear

Material: Oprilocon A (Dk 85), Tisitocon A (Dk = 180) Approval: 5,00D myopla, 1,50D astigmatism Modality: Overniont wear

Device Trade Name: Contex OK Material: Siflufocon A (dk 33)

1998, CONTEX INC

Approval: 3.00D myopia Modality: Daily Wear

5/

2004, BAUSCH + LOMB

Bausch + Lomb Vision Shaping Treatmen VST)

pproved Pilvale Label Trade Name • BE Retainel • Contex OK E System

- Econe Ontho K
- ISee2
- MesaGrand
- MiracLens
- MoonLens
- Orthefeeu
- REMIens
- VIDDK

Materials: Optilocon A (Dk 85) Approval: 5,000 myopia, 1,500 astigmatis Modality: Overnight wear



Timeline 1 summarizes the OrthoK trade names along with approved refractive error correction.

Myopia management is a general, holistic meaning and not equivalent to myopia control.

term myopia management has been used interchangeably with myopia control, but it is not the same thing according to the FDA. Myopia management is a general, holistic meaning and not equivalent to myopia control. With much evidence-based literature published on effective treatment modalities to slow myopia progression, perhaps treatment options will develop into the standard of care for children with myopia.⁸ Europe has granted marketing authorization approval (CE Mark) for several overnight OrthoK materials and designs with an indication of myopia control. See Timeline 2 for a summary of approvals.

As regulatory approval for overnight wear of OrthoK lenses approaches 20 years, researchers have studied the mechanism and efficacy of OrthoK for myopia correction and the effects in slowing the progression of myopia and axial length elongation in children. OrthoK's mechanism in correcting myopic refractive error works through hydraulic forces flattening the central corneal epithelium and steepening the paracentral cornea.9-11 OrthoK's mechanism in slowing myopia progression is not as completely understood, but it has been hypothesized that the paracentral steepening, along with central, non-uniform flattening (Figure 1), induces a relative peripheral refractive shift

and higher-order aberrations, which may be related to slowing axial length elongation.^{12,13}

OrthoK for Special Cases

Compared to OrthoK correction for myopia, there are significantly fewer research publications for using OrthoK for hyperopia and presbyopia. For myopic presbyopes, OrthoK creates a transition of an aspheric treatment zone on the cornea (Figure 1), creating a similar effect to a soft multifocal contact lens with a center-distance and gradual peripheral plus. While there are no indications specifically for presbyopia, many myopic presbyopes benefit from OrthoK's myopia correction with the aspheric treatment zone, creating a multifocal effect. OrthoK can also be customized to achieve monovision correction for those who require additional plus for near vision. Contrasting the mechanism of OrthoK for myopia, OrthoK for hyperopia acts oppositely, steepening the central cornea and increasing central thickness, surrounded by an annulus of paracentral flattening.14

There are no regulatory approvals for the hyperope and hyperopic presbyope, yet custom OrthoK lenses can be designed to reshape the cornea to correct hyperopia. Through case reports, hyperopia and hyperopic presbyopia

OrthoK provides a unique option to be spectacle and contact lens free during the day.

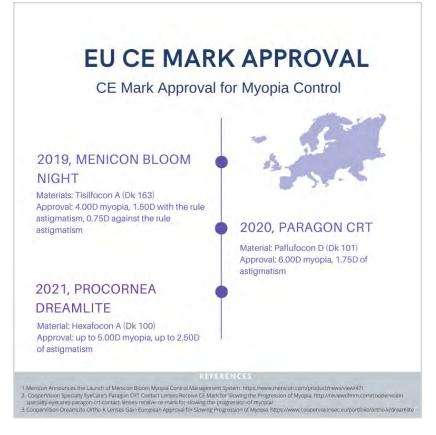

Timeline 2 summarizes CE Mark marketing authorization approvals for myopia control for overnight OrthoK materials and designs.

have been stated to be correctable through +2.00D.¹⁵ Custom OrthoK lenses have also been designed for post-laser refractive surgery patients who have experienced treatment regression.

Long-Term Benefits of OrthoK

There are other excellent reasons to prescribe OrthoK as an alternative to glasses, daytime contact lens wear, or refractive surgery. Outside of refractive surgery and extended wear for soft contact lenses, OrthoK offers patients the option for continuous corrected vision. While OrthoK is intended to be worn overnight, if a patient awakens in the middle of the night or when they wake up in the morning, they will have continuous clear vision, with and without lenses. From active lifestyles with sports involving dust and chalk to swimming and other water sports, OrthoK provides a unique option to be spectacle and contact lens free during the day.

Studies note that children wearing OrthoK lenses have a higher quality of life, are more self-confident, willing to try new things, and are more active in sports, with an increased total time spent outdoors.^{16, 17} Additionally, corneal changes induced by refractive surgery are permanent, making its option contraindicated for progressive myopes. In contrast, the treatment offered by OrthoK is generally reversible, and the parameters can be adjusted to compensate for the changes in refractive error.¹⁸ •



LEAH JOHNSON, OD, FAAO, FSLS, is the Director of Professional Affairs for CooperVision Specialty EyeCare, Americas. She is responsible for the development and implementation of clinical and educational programs supporting current and future eye care practitioners across the Americas and Asia Pacific. She is a graduate of the University of Houston College of Optometry where she also completed a postdoctoral fellowship in Cornea & Contact Lens. Afterwards, she practiced in Houston, Texas, with a concentration in specialty contact lenses. She currently serves as clinical adjunct faculty at the University of Houston College of Optometry, focusing on Myopia Management Services. Dr. Johnson is a fellow of the American Academy of Optometry and the Scleral Lens Education Society.

- 1 Efron, N., Morgan, P. B., & Woods, C. A. (2013). International survey of rigid contact lens fitting. *Optometry and Vision Science*, 90(2), 113–118. Retrieved from https://doi.org/10.1097/OPX.0b013e31827cd8be
- 2 Efron, N., Morgan, P. B., Woods, C. A., Santodomingo-Rubido, J., & Nichols, J. J. (2020). International survey of contact lens fitting for myopia control in children. *Contact Lens and Anterior Eye*, 43(1), 4–8. Retrieved from https://doi.org/10.1016/j.clae.2019.06.008
- 3 VanderVeen, D. K., Kraker, R. T., Pineles, S. L., Hutchinson, A. K., Wilson, L. B., Galvin, J. A., & Lambert, S. R. (2019). Use of Orthokeratology for the Prevention of Myopic Progression in Children: A Report by the American Academy of Ophthalmology. *Ophthalmology*, 126(4), 623–636. Retrieved from https://doi.org/10.1016/j.ophtha.2018.11.026
- 4 (FDA), U. S. Federal Drug Administration (1998). Summary of Safety and Effectiveness: CONTEX OK. Retrieved from https://www.accessdata.fda.gov/cdrh_docs/pdf/K973697.pdf
- 5 (FDA), U. S. Federal Drug Administration (2002). Pre-market Approval (PMA) Databases. Retrieved from https://www.accessdata.fda.gov/scripts/cdrh/cfdocs/cfpma/pma.cfm?id=P870024S043
- 6 Chamberlain, P., Peixoto-de-Matos, S. C., Logan, N. S., Ngo, C., Jones, D., & Young, G. (2019). A 3-year Randomized Clinical Trial of MiSight Lenses for Myopia Control. Optometry and Vision Science : Official Publication of the American Academy of Optometry, 96(8), 556–567. Retrieved from <u>https://doi.org/10.1097/OPX.00000000001410</u>
- 7 Chamberlain, P., & Arumugam, B. (2021). Myopia Progression on Cessation of Dual-Focus Contact Lens Wear: MiSight 1 day 7-Year Findings. (p. E-abstract 210049). Optom Vis Sci.
- 8 Bullimore, M. & Richdale, K. (2020). Myopia Control 2020: Where are we and where are we heading? *Ophthalmic and Physiological Optics*, 40, 254-270. Retrieved from <u>https://doi.org/10.1111/opo.12686</u>
- 9 Bullimore, M. A., & Johnson, L. A. (2020). Overnight Orthokeratology. Contact Lens and Anterior Eye, 43(4), 322–332. Retrieved from https://doi.org/10.1016/j.clae.2020.03.018
- 10 Nichols, J. J., Marsich, M. M., Nguyen, M., Barr, J. T., & Bullimore, M. A. (2000). Overnight Orthokeratology. *Optometry and Vision Science*, 77(5), 252–259. Retrieved from https://doi.org/10.1097/0006324-20005000-00012
- 11 Sridharan, R., & Swarbrick, H. (2003). Corneal response to short-term Orthokeratology lens wear. Optometry and Vision Science. Retrieved from https://doi.org/10.1097/0006324-200303000-00009
- 12 Nti, A. N., & Berntsen, D. A. (2020). Optical changes and visual performance with Orthokeratology. *Clinical and Experimental Optometry*, 103(1), 44–54. Retrieved from <u>https://doi.org/10.1111/cxo.12947</u>
- 13 Smith, E. L. 3rd. (2011, September). Prentice Award Lecture 2010: A case for peripheral optical treatment strategies for myopia. Optometry and Vision Science : Official Publication of the American Academy of Optometry. Retrieved from https://doi.org/10.1097/OPX.0b013e3182279cfa
- 14 Gifford, P., Alharbi, A., & Swarbrick, H. A. (2011). Corneal thickness changes in hyperopic Orthokeratology measured by optical pachometry. *Investigative* Ophthalmology and Visual Science. Retrieved from <u>https://doi.org/10.1167/iovs.10-6323</u>
- 15 Mitsui, I., Yamada, Y., & Yagi, Y. (2005). OSEIRT/Ortho-K Indication for the Hyperopia Patients. Investigative Ophthalmology & Visual Science, 46(13), 2063.
- 16 Lipson, M. J., Boland, B., & McAlinden, C. (2021). Vision-related quality of life with myopia management: A review. Contact Lens and Anterior Eye, 101538. Retrieved from https://doi.org/10.1016/j.clae.2021.101538
- 17 Zhao, F., Zhao, G., & Zhao, Z. (2018). Investigation of the Effect of Orthokeratology Lenses on Quality of Life and Behaviors of Children. *Eye & Contact Lens*, 44(5), 335–338. Retrieved from https://doi.org/10.1097/ICL.00000000000529
- 18 Kobayashi, Yasuko M.S.Yanai, Ryoji M.D., Ph.D.Chikamoto, Nobuhiko M.D., Ph.D.Chikama, Tai-ichiro M.D., Ph.D.Ueda, Kiichi M.D., Ph.D.Nishida, Teruo M.D., D. Sc. (2008). <u>Reversibility of Effects of OrthoK eratology on Visual Acuity, Refractive Error, Corneal Topography, and Contrast Sensitivity</u>. Eye & Contact Lens: Science & Clinical Practice, 34(4), 224–228.

Getting Started with Pediatric Orthokeratology

By Maria Liu, OD, PhD, MPH, MBA, FAAO



OrthoK is an excellent option for younger children who may not be able to handle contact lenses for daytime wear.

itting orthokeratology (OrthoK) in pediatric patients can be both challenging and highly rewarding. Due to its unique overnight wear modality, all the lens wear and care can happen at home under the parents' supervision. OrthoK is an excellent option for younger children who may not be able to handle contact lenses for daytime wear. Here is what you will need to get started treating your pediatric myopes with OrthoK, from the diagnostic instruments required to the talking points when consulting with patients and their parents.

Instruments Required for OrthoK Workups

In addition to an up-to-date comprehensive exam, several additional workups are critical in aiding the candidate selection, predicting the difficulty of the OrthoK fitting, and the anticipation of the likelihood of good visual outcomes.

Autorefraction vs. Subjective Refraction

Autorefraction is an essential procedure for OrthoK patients, both at the baseline and at each follow-up visit. As a result of the non-uniform central flattening and the higher-order aberration (HOA) induced by OrthoK,^{1,2} there is a significant lack of agreeability between the refractive results acquired by subjective refraction and autorefraction. While subjective refraction is heavily biased toward the input along the visual axis and is more influenced by ambient lighting and pupil size, autorefraction measures the eye's optics through a fixed sampling area and is relatively independent of pupil size.^{3,4} Consequently, autorefraction provides a more reliable and objective way of monitoring the residual refractive error during OrthoK treatment.

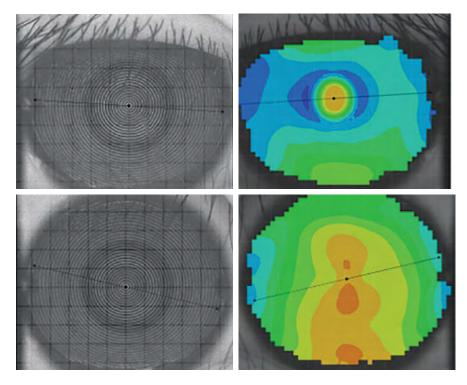

Figure 1. An eyelash distorting the tear film and the reflected Placido rings (top left), causing erroneous reading and topographical map (top right). The image of the Placido rings after the eyelash was pulled out of the way (bottom left) and the corrected color-coded map (bottom right).

Corneal Topography

Another critical auxiliary test for OrthoK fitting is corneal topography, which provides comprehensive information about the cornea, such as central curvature, magnitude, extent of toricity, and the asphericity at various chord lengths. Although there are different technology platforms available such as Placido-based topography, Scheimpflug-image based tomography, and OCT-based imaging systems, the Placido-based topography remains the most popular choice among OrthoK practitioners due to its lower cost, more CL-focused software features, and built-in OrthoK fitting algorithms. Note that the Placido-based topography has several limitations that may significantly impact the interpretation of OrthoK fitting.

First, unlike the Scheimpflug-image based tomography, which measures

Tools	Benefits
Autorefractor	 reliable & objective measurements useful for measuring residual refractive error
Corneal Topography - Placido-Based Systems	 comprehensive information about the cornea CL-focused software features built-in OrthoK fitting algorithms
Ocular Biometry	 detailed information (including keratometry, corneal pachymetry, white-to-white [WTW], pupil size, barycenter, and the axial components of the ocular structure) challenging to have a reliable quantification of the amount of myopia progression or axial elongation without a biometer axial length measurement on quarterly or semiannual basis is essential if myopia control is the primary indication of the treatment
OrthoK Fitting Sets	 follow recommended fitting guide can provide early feedback regarding vision and lens modifications provides "wow" factor for treatment

Table 1: What's Needed for Getting Started with OrthoK



Figure 2. An apparent pseudo-central island post-OrthoK (left) and the corresponding distorted Placido image (middle), due to tear film disruption caused by a mild central epithelial defect. The image was retaken after a drop of artificial tear showing ideal fitting (right).

the true corneal contour, Placido-based topographers measure the first reflective surface of the eye, which is the tear film. As a result, any factors that distort the tear film, such as trichiasis, epithelial defect, debris in the tear film, or tight-fitting facial mask, will induce errors in calculating the corneal curvature. (Figures 1-2)

Secondly, when the topography is measured with central fixation, the Placido rings are projected in reference to the visual axis rather than the pupillary axis, which, if not corrected in patients with significant angle kappa, can overestimate nasal-temporal asymmetry and the level of temporal decentration in post-OrthoK maps. (Figure 3)

Finally, although most corneal topographers are calibrated with simplified model eyes, the agreeability for important indices such as asphericity and peripheral elevation has not been thoroughly tested among various models of Placido-based topographers or across different platforms. Consequently, although corneal topography offers a powerful understanding of the overall corneal shape with great resolution before or during OrthoK treatment, practitioners need to take great caution in all steps, including image acquisition, data interpretation, and the utilization of topographical results in OrthoK management.

Ocular Biometry

As OrthoK is gaining significant popularity due to its dual benefit of myopia correction and axial growth inhibition, ocular biometry – which provides detailed information, including keratometry, corneal pachymetry, white-to-white (WTW), pupil size, barycenter, and the axial components

Ocular biometry is becoming an integral part of pediatric OrthoK management.

of the ocular structure – is becoming an integral part of pediatric OrthoK management. As the direct measurement of refractive change is not always available in OrthoK patients, the reliable measure of the change of axial length over time is crucial in quantifying the anti-myopia efficacy of the treatment. Note that axial elongation in children is a combined product of the physiological growth and the accelerated elongation that is visually driven.⁵ Due to the age-dependency of physiological growth and its significant individual variability, the axial inhibiting efficacy reported in clinical studies may not be readily applicable to every patient, especially in a population younger than those in the studies.

Additionally, although the precision of the measurement is much higher in interferometry-based biometers compared to that offered by high frequency A-scan ultrasonography, the axial length measured with an optical biometer is subject to potential confounding from the transient changes in choroidal thickness, such as diurnal variation6-8 or treatment-induced choroidal thickening,^{9,10} as the signal is reflected from the front surface of the RPE layer, not the sclera. As a result, the axial length should be measured around the same time of the day. Any axial shortening immediately after the initiation of OrthoK should be noted as a temporary change that may not be sustainable in the long run.

Another useful feature offered by optical biometers that tends to be overlooked is the WTW, which is a more reliable and repeatable technique in measuring the horizontal corneal diameter,¹¹ a critical variable determining the overall diameter of the OrthoK lens. As WTW measures corneal diameter to the sclera rather than the corneal junction of the limbus, it is usually slightly larger than the traditional HVID, which measures to the corneal junction of the limbus.¹¹ Depending on the manufacturers' techniques used in generating the fitting guidelines of their OrthoK lenses, an adjustment may be necessary to account for the difference between corneal diameter measured by HVID or WTW. In addition to the WTW feature, pupil size and pupil barycenter, a surrogate marker of angle kappa, are also available in most optical biometers and are considered critical predictive variables in the visual performance of any refractive treatment.¹²⁻¹⁴ Potential visual side effects such as glare, halo, and reduced contrast sensitivity should be discussed during the pre-fitting consultation for children with larger pupil size and significant angle kappa.

Fitting Sets

Although most of the OrthoK designs can be fitted empirically, having fitting sets available can significantly improve the fitting efficiency, allow immediate dispensability, and reduce frequency of visits, which can be highly valuable for practices with high patient volume and busy schedules. Not all companies provide fitting sets for their designs. For those that do, they can provide an initial assessment of the fitting relationship between the OrthoK design and cornea and be utilized as a "wow" factor for patients and parents. Additionally, the direct sideby-side comparison of the subtle differences in fluorescein patterns induced by small parameter changes allows the most effective understanding of the lens design and its clinical implication, which

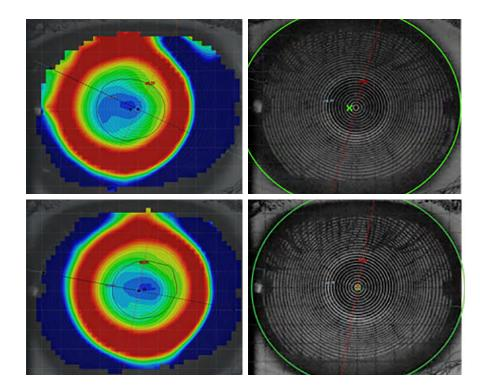

Figure 3. A post-treatment tangential map showing an apparent temporal decentration of the right lens due to uncorrected angle kappa (top left) and the corresponding Placido image showing the significant misalignment between the center of the Placido rings and the geometric center of the cornea (green X, top right). The tangential map showing ideal centration with corrected angle kappa (bottom left) and the corresponding Placido image showing good alignment between the center of the Placido rings and corneal center (bottom right).

Having fitting sets available can significantly improve the fitting efficiency, allow immediate dispensability, and reduce frequency of visits.

is usually not possible with an empirical fitting approach.

For patients and parents who have reservations about proceeding with this management option, a lens from the diagnostic fitting set can be appropriately selected and placed on the patient's cornea. After 20-30 minutes of in-office wear time, the lenses are removed, generally demonstrating a significant improvement in vision, creating the "wow" factor. This can solidify the decision to proceed with OrthoK treatment.

Discussion Points of the Pre-Fitting Consultation

A thorough and objective consultation is essential in setting up a realistic expectation in the long-term anti-myopia efficacy, the visual outcome of OrthoK treatment in children, and minimizing unnecessary dropout. Among all of the pertinent objective factors, including baseline level of myopia, age of myopia onset, rate of progression, amount of astigmatism and corneal toricity, pupil size, and any pre-existing ocular conditions, such as allergic conjunctivitis, trichiasis and/ or epiblepharon, and lagophthalmos, the level of myopia and the age of onset are the most important indicators of the longterm success of OrthoK treatment.^{15,16}

It has been well documented that the higher the level of myopia, the higher the risk of epithelial defects, the lower the probability of full correction, the faster the daytime regression of vision and more visual fluctuation, and the higher the dropout rate.¹⁷ As a result, practitioners need to be more proactive in early patient and parent education so that treatment can be initiated at lower levels of myopia to maximize the visual performance and the long-term safety of OrthoK.

Despite some recent hypotheses that the anti-myopia efficacy of OrthoK is less significant in lower myopes,18 the results have not been proven in any prospective studies with more rigorous designs that take into account the selection bias commonly seen in retrospective studies and the potential confounding factor of the age of the patients. As myopia tends to worsen with age, there is a positive association between the age of the patient and the severity of myopia in any random patient sample. In other words, patients with lower myopia are likely younger than those with higher myopia. However, note that comparing the relative axial elongation between a 6-year-old patient with -1.00D and a 10-year-old with -4.00D is statistically and clinically meaningless. The physiological axial elongation of the 6-year-old is much more significant than that of the 10-year-old, resulting in an apparently faster axial growth

and less myopia-controlling effect in the lower myope, which was primarily attributable to the confounding from the younger age of that subject. As the primary origin of most myopia-related retinal complications is excessive scleral stretching, it is plausible to expect a better accumulative outcome in preserving the histological and physiological characteristics of posterior sclera with early intervention to lower the risk of subsequent complications as a result of excessive scleral thinning and expansion.

Average Efficacy and Individual Variability

Concerning parent communication on the axial inhibiting efficacy of OrthoK treatment, it is important to discuss the average efficacy reported in the clinical studies and the significant individual variability responding to the treatment. Although the exact mechanisms explaining the treatment variability are not fully understood, the age of myopia onset is likely a significant contributing factor. The earlier the onset of myopia, the faster the progression, and likely the less efficacy of any intervention.19 Consequently, an objective discussion on the expected long-term outcome of OrthoK wear is crucial in guiding the patients' and their parents' long-term planning in this modality.

Long-Term Safety

In addition to the visual performance and the expected anti-myopia efficacy, another critical topic to discuss before the fitting is the long-term safety of OrthoK treatment and its relative advantages and limitations compared to other anti-myopia options, especially multifocal soft contact lenses (MFSCL).

In general, the risk of serious complications, such as microbial keratitis or non-infectious infiltrative keratitis, related to OrthoK wear is very low and not significantly higher than that of daytime soft contact lens (SCL) wear.17,20 It is especially important to emphasize to parents that proper lens wear and care and good compliance to routine follow-ups are the most significant factors on the patients' side to ensure the longterm safety of OrthoK wear. Although there is currently no direct comparison between overnight OrthoK and daytime MFSCL in the same clinical trial, the average axial inhibiting efficacy of OrthoK is comparable to that of MFSCL in various designs.14 Consequently, the decision for either option as a myopia control treatment for children with low to moderate myopia would be more dependent on the parents' perception of the treatment, the child's preference, their lifestyle, and the independence in lens wear and care, etc. Note that most anti-myopia clinical trials with either OrthoK or MFSCL have targeted low to moderate myopes between 8 to 12 years old. Anti-myopia efficacy results may not be perfectly applicable to younger patients or higher myopia. It is vital to ensure that parents interpret the evidence from the trials with a grain of salt rather than rigidly apply it to their child's outcome.

With careful patient selection, comprehensive workup, and thorough pre-fitting consultation, OrthoK in the pediatric population offers a unique combination of advantages, including effective control of excessive axial elongation and clear daytime vision without any correction. Parents' complete oversight of lens wear and care serves as an irreplaceable option in myopia management. •



MARIA LIU is an associate professor at UC Berkeley School of Optometry and the founder and chief of the Myopia Control Clinic of UC Berkeley Eye Center. She received her bachelor's degree of clinical medicine from Peking University, her OD from Pacific University, and her PhD and MPH from UC Berkeley. She is a world-renowned clinical researcher in the field of myopia, and her expertise focuses on the impact of complex multifocal environments on emmetropization and myopia development, as well as novel optical and pharmaceutical treatments in myopia retardation.

- 1 Hughes, R. P., Vincent, S. J., Read, S. A., & Collins, M. J. (2020). Higher order aberrations, refractive error development and myopia control: a review. Clinical & experimental optometry, 103(1), 68–85. https://doi.org/10.1111/cxo.12960
- 2 Nti, A. N., & Berntsen, D. A. (2020). Optical changes and visual performance with orthokeratology. Clinical & experimental optometry, 103(1), 44–54. https://doi.org/10.1111/cxo.12947
- 3 Jinabhai, A., O'Donnell, C., & Radhakrishnan, H. (2010). A comparison between subjective refraction and aberrometry-derived refraction in keratoconus patients and control subjects. Current eye research, 35(8), 703–714. https://doi.org/10.3109/02713681003797921
- 4 A Mirshahi, D Gerhardt, J Buehren, G Wellermann, GW K Steinkamp, T Kohnen; Differences Between Objective and Subjective Refractions Before and After LASIK: Impact of Optical Zone on Accuracy of Results. Invest. Ophthalmol. Vis. Sci. 2002;43(13):4156.
- 5 Jos Rozema, Sebastian Dankert, Rafael Iribarren, Carla Lanca, Seang-Mei Saw; Axial Growth and Lens Power Loss at Myopia Onset in Singaporean Children. Invest. Ophthalmol. Vis. Sci. 2019;60(8):3091-3099. doi: https://doi.org/10.1167/iovs.18-26247.
- 6 Hannah J. Burfield, Nimesh B. Patel, Lisa A. Ostrin; Ocular Biometric Diurnal Rhythms in Emmetropic and Myopic Adults. Invest. Ophthalmol. Vis. Sci. 2018;59(12):5176-5187. doi: <u>https://doi.org/10.1167/iovs.18-25389.</u>
- 7 Ranjay Chakraborty, Scott A. Read, Michael J. Collins; Diurnal Variations in Axial Length, Choroidal Thickness, Intraocular Pressure, and Ocular Biometrics. Invest. Ophthalmol. Vis. Sci. 2011;52(8):5121-5129. doi: <u>https://doi.org/10.1167/iovs.11-7364.</u>
- 8 Alanazi M, Caroline P, Alshamrani A, Alanazi T, Liu M. Regional Distribution of Choroidal Thickness and Diurnal Variation in Choroidal Thickness and Axial Length in Young Adults. Clin Ophthalmol. 2021;15:4573-4584 doi: <u>https://doi.org/10.2147/OPTH.S334619</u>
- 9 Lee J, H, Hong I, H, Lee T, Y, Han J, R, Jeon G, S: Choroidal Thickness Changes after Orthokeratology Lens Wearing in Young Adults with Myopia. Ophthalmic Res 2021;64:121-127. doi: 10.1159/000510715
- 10 Li Z, Cui D, Hu Y, Ao S, Zeng J, Yang X. Choroidal thickness and axial length changes in myopic children treated with orthokeratology. Cont Lens Anterior Eye. 2017 Dec;40(6):417–23.
- 11 Buckenham Boyle A, Namkung S, Shew W, Gokul A, McGhee CNJ, Ziaei M (2021) Repeatability and agreement of white-to-white measurements between slit-scanning tomography, infrared biometry, dual rotating Scheimpflug camera/Placido disc tomography, and swept source anterior segment optical coherence tomography. PLoS ONE 16(7): e0254832. https://doi.org/10.1371/journal.pone.0254832
- 12 Adam J Roy, Keith Holliday, Tonya Porter, Maggie Young, Alan J Lang, Edna Favela, Arturo Chayet, Enrique Barragan, Sandra Gomez; <u>The Effect of Pupil Size</u> and Decentration from Pupil Center on Visual Outcomes after Corneal Inlay Surgery for Presbyopia. Invest. Ophthalmol. Vis. Sci. 2014;55(13):1545.
- 13 Santodomingo-Rubido, J., Villa-Collar, C., Gilmartin, B., Gutiérrez-Ortega, R., & Suzaki, A. (2015). The effects of entrance pupil centration and coma aberrations on myopic progression following orthokeratology. Clinical & experimental optometry, 98(6), 534–540. https://doi.org/10.1111/cxo.12297
- 14 Liu, M., Sun, Y., Wang, D., Zhang, T., Zhou, Y., Zheng, H., & Liu, Q. (2015). Decentration of optical zone center and its impact on visual outcomes following SMILE. Cornea, 34(4), 392–397. doi: https://doi.org/10.1097/ICO.0000000000000383
- 15 Pauline Cho & Qi Tan (2019) Myopia and orthokeratology for myopia control, Clinical and Experimental Optometry, 102:4, 364-377, doi: 10.1111/cxo.12839
- 16 Wang, X, Yang, B, Liu, L, & Cho, P. Analysis of parental decisions to use orthokeratology for myopia control in successful wearers. Ophthalmic Physiol opt. 2020; 41: 3–12. doi: https://doi.org/10.1111/opo.12744
- 17 Liu, Y. M., & Xie, P. (2016). The Safety of Orthokeratology--A Systematic Review. Eye & contact lens, 42(1), 35–42. https://doi.org/10.1097/ICL.00000000000219
- 18 Fu AC, Chen XL, Lv Y, Wang SL, Shang LN, Li XH, et al. <u>Higher spherical equivalent refractive errors is associated with slower axial elongation wearing</u> orthokeratology_Contact lens & anterior eye: the journal of the British Contact Lens Association. 2016;39(1):62–6.
- 19 Wang B, Naidu RK, Qu X (2017) Factors related to axial length elongation and myopia progression in orthokeratology practice. PLOS ONE 12(4): e0175913. https://doi.org/10.1371/journal.pone.0175913
- 20 Bullimore, M. A., Mirsayafov, D. S., Khurai, A. R., Kononov, L. B., Asatrian, S. P., Shmakov, A. N., Richdale, K., & Gorev, V. V. (2021). Pediatric Microbial Keratitis With Overnight Orthokeratology in Russia. Eye & contact lens, 47(7), 420–425. <u>https://doi.org/10.1097/ICL.00000000000801</u>

Orthokeratology Designs for Myopia Management

By Andrew D. Pucker, OD, PhD, FAAO, FSLS, FBCLA

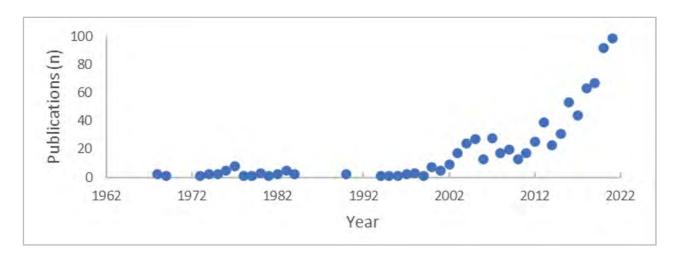

Figure 1: Number of OrthoK PubMed.gov publications by year

he art of orthokeratology (OrthoK) management has grown by leaps and bounds over the past decade. This increased appreciation in OrthoK likely stems from the synergy between OrthoK's ability to slow myopia progression and the explosion of OrthoK peer-reviewed literature (Figure 1),^{1,2} which helps guide our treatment strategies.

With these points in mind, this section will describe the anatomy of typical OrthoK lenses and how the literature has shaped our current understanding of modifying OrthoK lens parameters for myopia management. The conclusion will discuss common troubleshooting issues in OrthoK myopia management.

Standard Lens Parameters

Understanding the anatomy of the gas-permeable, rigid contact lenses used

for OrthoK is essential to maximizing visual benefits and slowing the progression of myopia. The core of an OrthoK design is the base curve, which corresponds to the optic zone region of the lens (Figure 2).³ With OrthoK, lenses are fit flatter than the patient's central keratometry values by an amount that roughly equals the patient's refractive error plus an additional amount called the Jessen factor (~+0.75 D).³ This extra amount of refractive error correction is essential because there is not a strict one-to-one relationship between base curve flattening and refractive error correction, and because the patient's refractive error regresses throughout the day.³ Thus, if a patient is overcorrected by a small amount, they will be roughly emmetropic by the end of the day. While investigators have evaluated different Jessen factors, there have been limited clinically meaningful differences found

between them.4,5

The curve peripheral to the base curve is the reverse curve, which is the region of the lens that is steeper than the base curve.³ This is the lens region where the fluid from the cells within the optic zone is pushed via lens-induced hydrodynamic forces. This fluid redistribution causes mid-peripheral corneal steepening, which subsequently causes induced relative peripheral retinal myopic defocus (myopic growth-stop signal).⁶

Regarding myopia control, the theory suggests that with higher myopic prescriptions there will be greater induced relative peripheral retinal myopic defocus induced by OrthoK because there will be greater mid-peripheral cornea steepening induced compared to refractive errors closer to emmetropia. This, in theory, should generate more significant stimulus for slowing myopic progression. Never-

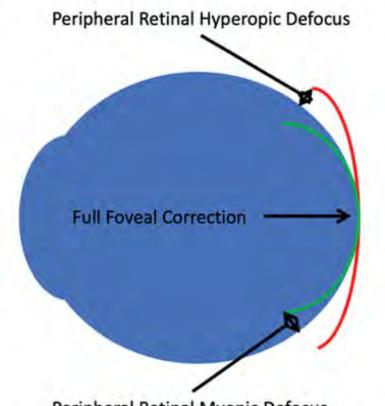

Peripheral Retinal Myopic Defocus

Diagram of image shell of myopic eye fully corrected with single vision spectacles or coated lenses (red) vs. orthokeratology or multifocal soft contact lenses (green).

theless, Yu et al. found that anisometropic patients did not have a greater slowing of myopic progression in the more myopic eye, casting doubt on this theory.⁷ This lack of additional effect in more myopic eyes could be due to a potential ceiling effect as demonstrated by soft multifocal contact lenses providing roughly equal treatment effects with +2.00D and +2.50D add lenses.^{8,9}

The curves peripheral to the reverse curve are the alignment curve and the peripheral curve.³ Each of these curves is integral for lens centration and stabilization. Some lenses may have an additional landing zone curve to promote lens alignment.¹⁰ The landing zone also creates the semi-seal needed to encourage the hydrodynamic forces that promote fluid redistribution from the central corneal region to the mid-peripheral corneal region. When studies have compared different standard OrthoK designs, no clinically meaningful differences in myopia control have been detected.^{11, 12}

Many modern OrthoK designs may also incorporate a toric alignment curve and/or peripheral curve, which are indicated to help with centration when more than about 30 μ m of corneal elevation difference is present between the two principal corneal regions as determined with topography.¹³ Toric OrthoK designs have been shown to improve lens fit, and Zhang et al. found that toric OrthoK designs provide significantly better myopia control than spherical OrthoK designs after one year of treatment. However, the additional treatment effect was small (0.04 ± 0.13 mm vs. 0.09 ± 0.13 mm).¹⁴ Toric OrthoK When studies have compared different standard OrthoK designs, no clinically meaningful differences in myopia control have been detected.

designs may promote better myopia control via optimizing lens alignment or inducing a more even treatment zone.

Optimizing Lens Parameters

Outside of toric designs, decreasing the optic zone diameter from the standard ~6 mm to ~5 mm or adding a concentric ring multifocal to the OrthoK design are the primary parameters that have been tested to determine if they provide better myopia control. In theory, reducing the optic zone diameter and having a smaller corneal treatment diameter would allow more of the retina to be exposed to peripheral hyperopic defocus, because more of the optics induced by the reverse curve would be within the pupil region. This modification is supported by Gifford et al., who found that prescribing lenses with smaller optic zones results in smaller corneal treatment zones that transition into a steeper mid-peripheral cornea at smaller distances from the corneal center.15

Guo et al. have since determined in a one-year trial that fitting a patient with lenses with a 5 mm treatment zone resulted in significantly slower myopia progression than fitting lenses with a 6 mm treatment zone.¹⁶ This same study determined that when comparing the slowing of a 5 mm optic zone lens to a historical spectacle control group, the 5 mm optic zone group had 89% less myopia progression than the spectacle control group.¹⁶ With regards to multifocal OrthoK designs, Loertscher et al. found that their experimental multifocal OrthoK lens provided significantly greater axial length growth slowing than standard OrthoK lenses at 18 months (-0.044 mm vs. 0.129 mm).¹⁷ To the best of the author's knowledge, there are no commercially available multifocal OrthoK designs in the United States, though they are likely on the horizon.

Three of the most commonly encountered issues in fitting OrthoK for myopia management purposes are inadequate refractive error correction, lens decentration, and lens binding.

Common Troubleshooting Issues

Three of the most commonly encountered issues in fitting OrthoK for myopia management purposes are inadequate refractive error correction, lens decentration, and lens binding (Figure 3).3, 18 Inadequate refractive error correction and lens decentration can often be alleviated by following the manufacturer's troubleshooting guide or switching to a toric OrthoK design.13 However, one added layer to prescribing OrthoK to young children is that some of the patients have small eyes (mean adult horizontal corneal diameter = 12.0 ± 0.5 mm).¹⁹ With OrthoK lenses being intra-limbal lenses covering most of the cornea, standard OrthoK diameters/ designs may not always be an option for

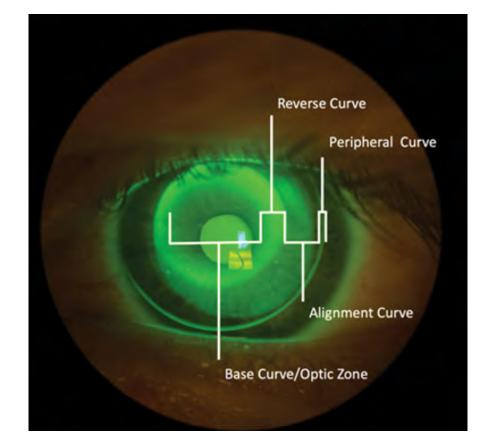

Figure 2: Slit lamp biomicroscopy image of OrthoK with lens regions noted

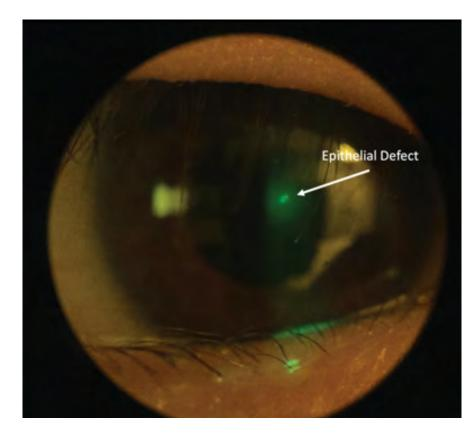

Figure 3: Example image of corneal damage secondary to OrthoK lens binding

children with small eyes. Therefore, a more customized OrthoK lens design may be needed to achieve acceptable vision.

Regarding lens binding, the landing zone curve can be flattened, which subsequently decreases suction, thereby loosening the lens. Cho et al. have also compared the frequency of lens binding in fenestrated and non-fenestrated OrthoK lenses. The authors found that fenestrations did not decrease the frequency of lens binding compared to non-fenestrated OrthoK lenses.¹⁸

Conclusion

OrthoK is currently an exciting option for slowing the progression of myopia. This versatile treatment regimen likely slows the progression of myopia by inducing peripheral retinal myopic defocus, though other factors such as decreased contrast sensitivity may play a role. While data suggest that manipulating elements such as lens optic zone diameter may improve myopia control efficacy, the explosion of research in this field may provide additional innovative options soon. •



ANDREW D. PUCKER, OD, PHD, FAAO, FSLS, FBCLA, is Senior Director of Drug Development at Lexitas Pharma Services, Inc. and an Assistant Professor and the Director of Clinical Research and Myopia Control at the University of Alabama at Birmingham. He earned his OD, MS, and PhD degrees from The Ohio State University.

- 1 Walline JJ, Jones LA, Sinnott LT. Corneal reshaping and myopia progression. Br J Ophthalmol 2009;93:1181-1185.
- 2 Cho P, Cheung SW, Edwards M. The longitudinal orthokeratology research in children (LORIC) in Hong Kong: a pilot study on refractive changes and myopic control. Curr Eye Res 2005;30:71-80.
- 3 Lipson M. Contemporary Orthokeratology: Bausch Health; 2019.
- 4 He Y, Liu L, Vincent SJ. Compression Factor and Visual Performance in Adults Treated With Orthokeratology. Eye Contact Lens 2021;47:413-419.
- 5 Ren Q, Yang B, Liu L, Cho P. Orthokeratology in adults and factors affecting success: Study design and preliminary results. Cont Lens Anterior Eye 2020;43:595-601.
- 6 Damani JM, Annasagaram M, Kumar P, Verkicharla PK. Alterations in peripheral refraction with spectacles, soft contact lenses and orthokeratology during near viewing: implications for myopia control. Clin Exp Optom 2021;1-10.
- 7 Yu LH, Jin WQ, Mao XJ, Jiang J. Effect of orthokeratology on axial length elongation in moderate myopic and fellow high myopic eyes of children. Clin Exp Optom 2021;104:22-27.
- 8 Chamberlain P, Peixoto-de-Matos SC, Logan NS, Ngo C, Jones D, Young G. <u>A 3-year Randomized Clinical Trial of MiSight Lenses for Myopia Control.</u> Optom Vis Sci 2019;96:556-567.
- 9 Walline JJ, Walker MK, Mutti DO, et al. Effect of High Add Power, Medium Add Power, or Single-Vision Contact Lenses on Myopia Progression in Children: The BLINK Randomized Clinical Trial. JAMA 2020;324:571-580.
- 10 Marcotte-Collard R, Simard P, Michaud L. <u>Analysis of Two Orthokeratology Lens Designs and Comparison of Their Optical Effects on the Cornea.</u> Eye Contact Lens 2018;44:322-329.
- 11 Chen R, Yu J, Lipson M, et al. Comparison of four different orthokeratology lenses in controlling myopia progression. Cont Lens Anterior Eye 2020;43:78-83.
- 12 Nakamura Y, Hieda O, Yokota I, Teramukai S, Sotozono C, Kinoshita S. <u>Comparison of myopia progression between children wearing three types of orthoker-atology lenses and children wearing single-vision spectacles</u>. Jpn J Ophthalmol 2021;65:632-643.
- 13 Tomiyama ES, Logan AK, Richdale K. <u>Corneal Elevation, Power, and Astigmatism to Assess Toric Orthokeratology Lenses in Moderate-to-High Astigmats.</u> Eye Contact Lens 2021;47:86-90.
- 14 Zhang Y, Chen YG. <u>Comparison of myopia control between toric and spherical periphery design orthokeratology in myopic children with moderate-to-high corneal astigmatism</u>. Int J Ophthalmol 2018;11:650-655.
- 15 Gifford P, Tran M, Priestley C, Maseedupally V, Kang P. <u>Reducing treatment zone diameter in orthokeratology and its effect on peripheral ocular refraction</u>. Cont Lens Anterior Eye 2020;43:54-59.
- 16 Guo B, Cheung SW, Kojima R, Cho P. <u>One-year results of the Variation of Orthokeratology Lens Treatment Zone (VOLTZ) Study: a prospective randomised clinical trial.</u> Ophthalmic Physiol Opt 2021;41:702-714.
- 17 Loertscher M, Backhouse S, Phillips JR. Multifocal Orthokeratology versus Conventional Orthokeratology for Myopia Control: A Paired-Eye Study. J Clin Med 2021;10.
- 18 Cho P, Chan B, Cheung SW, Mountford J. Do fenestrations affect the performance of orthokeratology lenses? Optom Vis Sci 2012;89:401-410.
- 19 Bergmanson JP, Martinez JG. Size does matter: what is the corneo-limbal diameter? Clin Exp Optom 2017;100:522-528.

Orthokeratology: Scheduling Patients for Success

By Nick Despotidis, OD, FAAO, FCOVD, FAAOMC



Improvements in scheduling and patient management can streamline the process and minimize the stress of introducing myopia management into your office.

xamining an orthokeratology
(OrthoK) patient after their first
night of wear is often accompanied by feelings of anticipation.

A doctor may wonder, *how good will the vision be*? Patients and parents may also have questions racing through their minds. It's not unusual for an anxious parent to share some of those questions at the first follow-up visit. A typical conversation might start like this:

"It took half an hour to put the lenses on last night. It was much harder than during the in-office lesson. There was a lot of discomfort – is that normal? My child's eyeglasses did not work this morning, but their vision is blurry without them, so how will they see at school? I'm really concerned!" This type of interaction creates stress for the parent, patient, and doctor alike. Improvements in scheduling and patient management can streamline the process and minimize the stress of introducing myopia management into your office. What follows are systems developed from years of focusing on this exciting subspecialty, resulting in a more enjoyable environment to practice within. In addition, a well-designed OrthoK schedule helps cultivate patient referrals and eliminates the need for external marketing for practice growth. Some key insights are presented below.

Thinking of Parents' Needs When Creating a Schedule

As a practice integrates OrthoK, its appointment schedule may be occupied

TIMING ALLOTTED FOR EACH VISIT

Virtual parent	20
conference*	minutes
Consultation	90 minutes
Application and removal class [*] (A&R)	90 minutes
Follow-up	20
visits	minutes

*Notice the terms used throughout the OrthoK process, such as parent conference, homework, pass, quiz. These terms mirror what most families are familiar with and aid scheduling compliance. by traditional eye exams, medical evaluations, or soft contact lens check-ups; frequently, OrthoK visits are "squeezed in." In turn, a lack of order radiates throughout the office. This may create a busy practice but not necessarily a happy one. Why is being busy so bad? It can inhibit patient referrals and make staff and doctors miserable. When an office fails to control its schedule, practitioners may end up working harder and longer, all while feeling less fulfilled (not to mention, often less successful too).

OrthoK is much more than a contact lens fit. These visits require more time than is necessary to strictly fit lenses.

OrthoK is much more than a contact lens fit. These visits require more time than is necessary to strictly fit lenses. Sufficient time throughout the appointments is crucial to answer parents' questions and to fulfill their conscious and subconscious needs. An example of a conscious need is confirming their child is seeing clearly during the day, while another is assuring their eyesight is not rapidly deteriorating.

However, a subconscious concern may be the guilt associated with their child's myopia progression. Most parents recognize the role of genetics in myopia development, and they aren't surprised to learn that the environment may also contribute to their child's nearsightedness. On follow-up visits, practitioners can advocate for parents by speaking to

TASKS PERFORMED AT EACH VISIT

Virtual parent conference	Parent and child history, online habits, main concerns
Consultation preliminary testing	Retinal photos, autorefraction, keratometry, topography, biometry
Consultation testing	Refraction, biomicroscopy, binocularity, diagnostic lenses
Application and removal (A&R)	Apply and remove lenses three times, review compliance forms
Follow-up visits	Topography, refraction with and without lenses, biomicroscopy

children about, for example, moving their smartphones outside their rooms when they're studying or sleeping. Coming from a health professional, this advice carries weight and reaffirms what parents often preach to their kids. Never underestimate the value parents place on this discussion.

A structured OrthoK schedule can provide success to the practice while offering elite care to patients. It's also sustainable over the long term, without exhausting doctors or staff. Here is a summary of the types of visits that are included in a well-structured OrthoK practice.

Virtual Parent Conference

Myopia management typically begins with an in-person consultation, but before that, consider assigning a doctor to call the parent beforehand. This technique has been particularly useful during the pandemic when safety protocols have become paramount, though it can detract from family engagement on the day of the visit. This short, virtual parent conference helps solidify the relationship between the doctor, parent, and child, too. It also serves a vital role in obtaining a patient's detailed medical history so that on the day of the in-office consultation visit, more time can be focused on making the child feel safe as they undergo testing. This added step shows that you care as a doctor, making the practice worthy of discussion.

Initial Consultation

Consider allotting 90 minutes for the initial consultation, which typically includes preliminary testing and a financial discussion.

Some practices require parents to reserve their child's appointment with a deposit to discourage no-shows. A deposit also ensures that parents who commit to the consultation are serious and eager about finding the best solution for their child's vision problem. The consultation begins with preliminary testing: autorefraction, topography or tomography, keratometry, optical biometry, and retinal photographs. Consider having a prize ready for the child (as predetermined during the virtual parent conference); this can range from a bag filled with snacks to a small toy. The gift deflects the child's attention from testing stress to something much more pleasant. A parent's interest in controlling their child's myopia with OrthoK does not mean their child will share in their enthusiasm. A little leverage by way of a small prize often assures the child's cooperation.

The doctor's objective during the consultation is threefold: gain the child's trust, establish confidence with the parents, and fit the child properly. Consider starting every visit by speaking directly with the child, reinforcing that they are not at the office to get contact lenses, but instead, they are trying to find the best option for correcting their vision. Assure them that recommendations will be discussed with their parents in their presence so that they can participate in the discussion. This helps the child feel empowered, no matter their age. Beginning the examination after gaining the child's trust is worthwhile, whether it takes mere minutes or much longer.

Once the initial evaluation has been completed, make a confident recommendation based on the examination findings. Continue to make time to answer all of the parents' questions. Never rush. Questions may include the side effects of overnight OrthoK wear, the child's ability to care for OrthoK lenses, or the child's obsession with online games or social media.

After patiently addressing all of the questions, many offices move on to the fee discussion for the program. Many practices may have a technician or office

APPLICATION AND REMOVAL (A&R) TASK LIST

TIMING	TASK
Upon enrollment	Eye drop homework*
Before training	Homework reminder
During training	Proficiency is demonstrated three times
During training	Compliance forms read and signed
After training	Call to answer remaining questions
After training	Five-question oral quiz*

*Notice the terms used throughout the OrthoK process, such as parent conference, homework, pass, quiz. These terms mirror what most families are familiar with and aid scheduling compliance.

manager discuss the fees of the OrthoK program, while in other offices, the doctors do this. Some have found it beneficial to bring the family to a separate room to review the program's cost and answer any further questions.

Then, consider scheduling the first few appointments at the end of the consultation. Proactively scheduling appointments may seem like a minor step, but it has enormous benefits because it avoids squeezing patients into a busy schedule after the application and removal class.

Application and Removal (A&R) Instruction

This appointment, which usually takes place two weeks after the initial consul-

tation, can make or break most programs. It's a pivotal time for both the child and the parents. For example, a parent may experience buyer's remorse if the child struggles during the lesson. To make things go smoothly, be proactive at the outset of enrollment. At the initial consultation, have a technician teach the child how to instill eye drops and ask them to practice daily up to their A&R class. Other beneficial tools include handouts and eye drop instillation videos to assist the child if further support is needed.

Correspond with parents a week before their child's class to confirm their child is practicing, and offer support if needed. While this step is not mandatory, without it, a child may show up to the lesson without having practiced, making the training longer and more arduous for the technician, their parents, and themselves. Refer to eye drop instillation practice as homework, which is a crucial play on words since students are certainly used to completing homework, if not necessarily practicing.

On the day of the in-office A&R training, have the care kit and compliance forms prepared with the OrthoK lenses. Consider asking the parents to wait in the reception room until the child can independently apply and remove the lenses two times, after which the parents are brought in to witness the third attempt. Some parents may want to video record their child's technique to use as reference later.

Once the child displays proficiency, the technician should review the compliance forms with the parent and child. Have the child initial the compliance form themselves so they understand it's their responsibility, not their parents'. Parents should also sign consent forms at this visit.

Some practices inform the child that a short "quiz" will be given on their follow-up visit, assuring they understand the nuances of the procedure. Sample questions might include: *What solution do you use to rinse the OrthoK lenses? How often do you dispose of the case?*

To avoid the bottleneck and stress encountered at the first follow-up, consider proactively calling and emailing parents to answer the plethora of questions that often accompany the first few nights of wear. This frees up the staff and doctors, solidifying the office's relationship with parents during a very stressful time in the program. It cannot be overstated: consistent communication with parents and patients yields healthy growth and stability for the practice.

Consistent communication with parents and patients yields healthy growth and stability for the practice.

Follow-up Visits

Traditionally, patients are seen the day after their A&R class, one week, one month, and every three months thereafter. These visits are opportunities to do more than merely check how a lens fits. During each visit, discuss the benefits of limiting screen time and increasing time outdoors and in-person activities. Consider emailing every parent after their child's appointments to assure all questions were answered to their satisfaction. Articles embedded in the email that reinforce recommendations are an excellent source of additional education. The concern doctors show for the patient at each follow-up helps create the "wow" factor, and it also helps differentiate practices. Here is where the opportunity lies (or is lost): making the time to make every family feel special and well-cared for.

Conclusion

Encourage referrals with consistent communication with parents and individualized discussions with their children about factors that affect their vision and their health. Making the time through intentional scheduling is paramount. Squeezing OrthoK patients in between other types of visits undermines hard work.

Thinning the patient schedule to allow more time for each OrthoK visit – whether with a virtual parent conference, an initial consultation, an A&R class, or a follow-up visit – takes a leap of faith, but it is precisely this that wows parents into becoming supporters and referrers of your care.

This sounds simple, but making time to speak with families to convert them to raving fans takes courage. For the same reason, it's precisely why many practitioners will never make this commitment. In turn, they may never realize the practice they desire: one that provides them with respect from patients and their staff while maintaining freedom outside their offices.

Dare to be different: have the courage to make the tough decision to design your schedule in a way that lays the groundwork for consistent practice growth.



NICK DESPOTIDIS, OD, FAAO, FCOVD, FAAOMC, is a pioneer in the use of orthokeratology contact lenses. His TEDx talk, <u>A Childhood Disease Worth Preventing</u>, has been translated into six languages. He is also the lead author of the book, <u>A Parent's Guide to Raising Children with Healthy</u> <u>Vision</u>. Dr. Despotidis graduated with honors from The State College of Optometry in New York and later completed a residency in Vision Therapy/Pediatric Vision. Dr. Despotidis is a Fellow of the American Academy of Orthokeratology and Myopia Control (FAAOMC).

The Orthokeratology Process from Start to Finish

By Michael J. Lipson, OD, FAAO, FSLS, and Jennifer Harthan, OD, FAAO, FSLS



PHOTO CREDIT: GETTY IMAGESVANDRESR

Before initiating treatment, ECPs should have important conversations on all aspects of OrthoK wearing, lens care, follow-up, and expectations to ensure successful outcomes.

any factors influence the rate of myopia progression, including the patient's degree of myopia at baseline,

ethnicity, age, number of myopic parents, amount of near work performed, time spent outdoors, and urban or rural location.¹⁻⁴ When deciding to initiate orthokeratology (OrthoK) treatment, these risk factors, and several others, should be considered. It has been reported that the risk of sight-threatening complications increases with increasing myopia (greater than -6.00D) and axial length elongation (greater than 26.00 mm).⁵ Thus, myopia management intervention should be initiated even at low levels of myopia to prevent potential complications, including cataracts, glaucoma, retinal detachments, and myopic maculopathy. Intervention should be considered for children who are considered pre-myopes (between $\pm 0.75D$ and $\le -0.50D$) and have a combination of other risk factors present, and treatment should be initiated for those children who exhibit progressing myopia, $\le -0.50D$ in the relaxed accommodative state.⁶

OrthoK treatment should provide control of myopia progression of approximately 30-60%.⁷ However, if a patient is not achieving sufficient myopia management, alternative therapies or additive therapies should be considered. Adverse events or non-compliance with treatment warrants discontinuation of OrthoK wear.^{8,9} Children <14 years of age wearing OrthoK for two years who stopped wear had increased axial length growth, most likely due to thinning of the choroid during the post-treatment period. However, upon reinstatement of OrthoK treatment, axial length elongation slowed, suggesting OrthoK should be worn throughout the critical age periods when myopia is most likely to progress.¹⁰

How to Monitor Myopia Progression

Myopia progression is monitored by refractive error and/or axial length changes.^{4,11} Both measures should be monitored during OrthoK treatment. It is difficult to assess the true progression of myopia based on refractive error alone, as the patient's refractive error may vary both throughout the day and from day to day. Pupil diameter, OrthoK treatment zone size, induced higher-order aberrations, lens warpage from handling, and the age of the lens may all contribute to variations in the patient's refractive error. For patients wearing OrthoK to manage myopia progression, refractive error should be assessed, but more importantly, the axial length should be measured before and during treatment.^{12,13}

Essential Factors to Consider for Success with Myopia Management

Myopia management can be rewarding for everyone involved – the practitioner, staff, patient, and family members. Before initiating treatment, ECPs should have important conversations on all aspects of OrthoK wearing, lens care, follow-up, and expectations to ensure successful outcomes. Training should be performed with providers and staff to ensure everyone in the office is fully equipped and educated to manage patients enrolled in myopia management programs.

When patients are being considered for a myopia management program, particularly OrthoK, practitioners should thoroughly evaluate their risk factors, ocular and medical history, axial length measurements, cycloplegic refraction, corneal shape, binocular vision status, and ocular health.¹⁴ Extensive education should be done to review the risks and benefits of OrthoK with the patient and/or parents. The most important safety and overall success factors with OrthoK are compliance with lens wear, lens care (handling, cleaning, and disinfection), and adherence to the recommended follow-up schedule.¹⁵

Long-Term Effect on Axial Length

OrthoK has been shown to slow axial elongation in myopic children. Because

the rate of axial elongation is fastest for children under 10 years of age,¹⁶ the younger a patient starts OrthoK, the more significant the impact on limiting the ultimate axial length of the patient as an adult. Recent studies have assessed the long-term risks involved with OrthoK and risks associated with myopia due to longer axial length.^{15,17,18} Results of these studies show that the risks of vision loss associated with OrthoK are less than the risk of vision loss from complications associated

Refractive error should be assessed, but more importantly, the axial length should be measured before and during treatment.

with myopia over a person's life. Initiating treatment, such as OrthoK, to slow axial elongation can provide long-term benefits for patients to reduce the risk of vision loss throughout patients' lifetimes.

Does Treatment Zone Size Matter?

Efforts to optimize the effect of OrthoK slowing axial elongation with lens design changes are ongoing. One factor gaining significant attention is the back-optic zone diameter (BOZD). The working theory is that reducing the BOZD will result in a smaller treatment zone (TZ) diameter on the cornea. With that, a greater area of myopic defocus is created on the retina from the ring of plus power. Results of studies show trends that suggest this may be true but are not conclusive. For example, one study found that reducing the TZ did not change the peripheral refraction.¹⁹ In the first randomized clinical trial investigating BOZD,²⁰ the one-year results showed a trend toward less axial elongation with smaller BOZD. Retrospective studies show trends toward this effect but do not draw completely unanimous conclusions.^{21,22} Assessing myopia progression rates, slow progressors after OrthoK have statistically smaller BOZD than fast progressors. However, no correlation was found between TZ diameter size and axial elongation.²² Although smaller BOZD shows a trend toward creating slower axial elongation, other factors may come into play.

Is the Effectiveness Sustained After Treatment is Discontinued?

The answer to whether effectiveness is sustained after OrthoK treatment is discontinued is not simple. There are multiple factors to consider, such as baseline degree of myopia, ethnicity, age at initiation, age at discontinuation, length of OrthoK treatment, and individual differences. While axial elongation is slowed during OrthoK treatment, discontinuation may result in variable responses. One study demonstrated that those who discontinued at 14 years of age or younger would show progression at a rate similar to what they had before OrthoK treatment.10 Articles have discussed the potential for a rebound effect, where the rate of myopia progression is faster after treatment discontinuation compared to before treatment. No studies have shown a rebound effect with OrthoK. From reported clinical experiences, some axial length growth may occur if OrthoK treatment is discontinued after age 18, but it is likely to be minimal. Overall, close monitoring of refraction and axial length after discontinuation of OrthoK (every three to six months) is recommended.¹⁴•



MICHAEL LIPSON, OD, FAAO, FSLS, is recently retired from his position as an optometrist/associate professor at University of Michigan, department of Ophthalmology and Visual Science. His clinical practice involves specialty contact lenses: OrthoK, keratoconus, post-corneal transplant, post-refractive surgery, and severe dry eye patients. He has published peer-reviewed clinical research studies on OrthoK, vision-related quality of life, myopia management, and new lens designs. He lectures nationally and internationally on those same topics. Dr. Lipson developed a validated questionnaire to assess vision-related quality of life for all types of vision correction, including OrthoK. He has authored chapters in textbooks on OrthoK, scleral lenses and general contact lens topics. Dr. Lipson is the author of the book *Contemporary OrthoKeratology*. He also is a reviewer for a number of highly respected peer-reviewed journals in the ophthalmic community. He is a consultant to the specialty contact lens industry, emphasizing OrthoK education. He is on the GPLI Advisory Board, served as Vice President of the Scleral Lens Education Society, and served on the Scleral Lens Education Society Board for many years.



JENNIFER S. HARTHAN, OD, FAAO, FSLS, is a graduate of the Illinois College of Optometry (ICO). After completing a residency in Cornea and Contact Lenses at ICO, she became a full-time faculty member. Dr. Harthan is a Professor at ICO and Chief of the Cornea and Contact Lens Center for Clinical Excellence at the Illinois Eye Institute. Dr. Harthan is a Fellow of the American Academy of Optometry, and Scleral Lens Education Society, and she serves on the advisory boards for the International Kerato-conus Academy and the GPLI. Dr. Harthan is a founding member of the SCOPE (Scleral Lenses in Current Ophthalmic Practice Evaluation) research team. Dr. Harthan is the 2022 recipient of the Dr. Edward S. Bennett GPLI Educator of the Year award. She has numerous publications on the topics of complex contact lens fits and anterior segment disease. Dr. Harthan is actively involved in ocular surface disease and contact lens research, and she lectures on these topics at national meetings.

- 1 Bullimore MA. Richdale K. Myopia control 2020: Where Are We and Where Are We Heading? Ophthalmic Physiol Opt 2020;40:254-70.
- 2 Cho P, Cheung SW. Protective Role Of Orthokeratology In Reducing Risk Of Rapid Elongation: A Reanalysis Of Data From the ROMIO and TO-SEE Studies. Invest Ophthalmol Vis Sci 2017;58:1441-6.
- 3 Kurtz D, Hyman L, Gwiazda JE, et al. <u>Role Of Parental Myopia In The Progression Of Myopia And Its Interaction With Treatment In COMET Children</u>. Invest Ophthalmol Vis Sci 2007;48:562-70.
- 4 Vincent SJ, Cho P, Chan KY, et al. <u>CLEAR-Orthokeratology. Contact Lens Anterior Eye</u>. 2021 Apr;44(2):240-269.
- 5 Tideman JWL, Snabel MCC, Tedja MS, et al. Association of Axial Length With Risk Of Uncorrectable Visual Impairment For Europeans With Myopia. JAMA Ophthalmol 2016;134:1355:63.
- 6 Flitcroft DI, He M, Jonas JB, et al. IMI—Defining And Classifying Myopia: A Proposed Set Of Standards For Clinical And Epidemiologic Studies. Invest Ophthalmol Vis Sci. 2019;60:M20–M30.
- 7 Gifford KL, Richdale K, Kang P, et al. IMI- Clinical Management Guidelines Report. Invest Ophthalmol Vis Sci 2019;60. M184-M204.
- 8 Cheung SW, Boost MV, Cho P. Pre-treatment Observation Of Axial Elongation For Evidence-Based Selection Of Children In Hong Kong For Myopia Control. Cont Lens Anterior Eye 2018;42:392-8.
- 9 Cho P, Boost MV. Blanket Therapy, One Size Fits All, Or Personal Tailoring For Myopia Control? Cont Lens Anterior Eye 2018;41:403-4.
- 10 Cho P, Cheung SW. Discontinuation of Orthokeratology On Eyeball Elongation (DOEE). Cont Lens Anterior Eye 2017;40:82-7.
- 11 Cho P, Cheung SW, Boost MV. Categorization Of Myopia Progression Determined By Change In Refractive Error And Axial Elongation And Their Impact On Benefit Of Myopia Control Using Orthokeratology. PLoS One 2020;15:e0243416.
- 12 Cheung SW, Cho P. Validity Of Axial Length Measurements For Monitoring Myopic Progression In Orthokeratology. Invest Ophthalmol Vis Sci 2013;54:1613-5.
- 13 Chamberlain P, de la Jara PL, Arumugam B, et al. <u>Axial length Targets For Myopia Control</u>. Ophthalmic Physiol Opt. 2021;41:523-531.
- 14 Gifford K, Richdale K, Kang P, et al. IMI Clinical Management Guidelines Report. 2018. Invest Ophthalmol Vis Sci. 2019;60:M184–M203.
- 15 Bullimore MA, Ritchey ER, Shah S, et. al. The Risks and Benefits of Myopia Control. Ophthalmology. 2021;128:1561-1579.
- 16 Cho P, Cheung SW. Retardation of myopia in orthokeratology (ROMIO) study: A 2-year randomized clinical trial. Invest Ophthalmol Vis Sci 2012;53:7077–7085.
- 17 Bullimore MA, Mirsayafov DS, Khurai AR, et al. Pediatric Microbial Keratitis With Overnight Orthokeratology in Russia. Eye Cont Lens 2021;47:420-5.
- 18 Gifford KL. Childhood And Lifetime Risk Comparison Of Myopia Control With Contact Lenses. Cont Lens Ant Eye. 2020; 43:26-32.
- 19 Gifford P, Tran M, Priestley C, et al. <u>Reducing Treatment Zone Diameter In Orthokeratology And Its Effect On Peripheral Ocular Refraction</u>. Cont Lens Ant Eye. 2020;43:54-59.
- 20 Guo B, Cheung S-W, Kojima R, et al. <u>One-year Results of the Variation of Orthokeratology Lens Treatment Zone (VOLTZ) Study: A Prospective Randomised</u> <u>Clinical Trial</u>. Ophthalmic Physiol Opt. Published online may 15, 2021.
- 21 Paune J, Fonts S, Rodriguez L, et al. The Role of Back Optic Zone Diameter in Myopia Control with Orthokeratology Lenses. J. Clin. Med. 2021; 10, 336.
- 22 Guo B, Cheung S-W, Cho P. Treatment Zone Characteristics In Children With Slower Axial Elongation After Orthokeratology Treatment. ARVO abstract 2021.

The Modern Myopia Management treatment your patients deserve



WHY COMPROMISE? Still prescribing old Ortho-K lens designs? Maintaining costly diagnostic sets? Fitting from limited, standardardized parameters?

Consider MOONLENS, a unique contact lens featuring a modern design and fitting system that helps temporarily correct and manage myopia. With a proprietary algorithm, MOONLENS allows more customization for each individual patient eye, promoting first-fit success.



GET MOONLENS CERTIFIED TODAY! artoptical.com/mooncertification

Vision Shaping Treatment VST

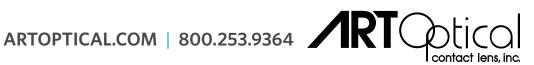

CATEGORY LEADING BRANDS | EXPERT CONSULTATION | NO-WORRY WARRANTY PROGRAM

All Rights Reserved. ^{TM/®} denotes trademark of KATT Design Group Inc. All other product names are trademarks of their respective owner.

Effective Communication for Laboratory Consultation

Bruce Morgan, OD, FAAO, and Bethany Peebles, FAAO, ABOC, NCLE-AC

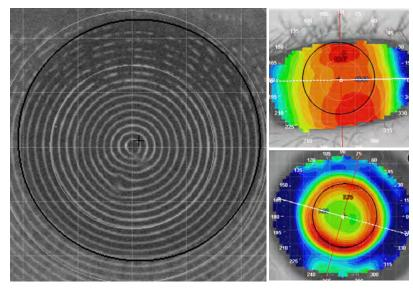

Figure 1: Distorted central mires; Figure 2 (top right): Narrow aperture (vertical chord length is only 5.6mm); Figure 3: Treatment ring is well centered and complete.

rofessional golfers often rely on their caddies to enhance their chances of success. This is particularly true when the caddy is local and knows the golf course design like the back of their hand. Likewise, contact lens labs and their consultants are there to enhance the success of practitioners when fitting orthokeratology (OrthoK) lenses (along with other specialty fits). The lab consultant cannot fit the lens for you, but their deep understanding of their lens designs and troubleshooting can certainly enhance a practitioner's success and efficiency as they navigate through the process. Therefore, even the most proficient and experienced fitters see the value of having that lab consultant with them as support to serve the patient in the best possible manner.

Effective communication is essential to success in any team environment, particularly when the team is not in the same room, as is the case with lab consultants. The practitioner's responsibility is to provide the most accurate and detailed information possible when working with the consultant on a fit. This could include past patient history with contact lenses, overall goals of the patient, thorough description of the lens fit, imaging such as corneal topography (particularly vital with OrthoK), photography, videos, and horizontal or diagonal visible iris diameter along with, of course, keratometry, refraction, and best corrected visual acuity (BCVA) data. For OrthoK fits, topography and photos or videos of the fluorescein pattern provided to the consultant are particularly

helpful since the consultant is essentially "flying blind" without them.

Topography

With topography vital to the success of OrthoK, obtaining accurate pre-fit and post-fit images should be front and center for the practitioner. Taking multiple captures is perhaps the best way to ensure quality and valuable information for both practitioners and consultants. It is recommended that at least four images of each eye be taken at baseline to prove repeatability and accuracy. For children, it is common to need more than four images per eye.

When taking topographies, it is vital to obtain the widest possible capture, which may require manual separation of the lids. The tear film quality must be optimized, and instilling artificial tears may be necessary. For Placido disc topographers, reviewing the actual ring reflections versus the color map can help detect irregularities in the tear film that may degrade the image significantly. Incomplete rings or rings that are blending into one another (ring jamb) are a sign that the tear film was irregular or that the capture was impeded by a lid or even the eyelashes. (Figures 1 and 2)

Sending a topography image that is not accurate, out of focus, or is cut off superiorly or inferiorly will be of little use to you or the consultant. When sending the topography image, make sure you use the proper scale (most likely normalized power) and display (i.e., tangential power and/ or axial power, etc.) that the particular lab requests. Some labs may have topography It is important to center the lens before assessing the fluorescein pattern manually.

software that coincides with the practitioner's brand of topographer. In that case, it is ideal to send the entire patient file to the consultant. This allows the consultant to manipulate the scale and displays as needed and is particularly helpful when looking at post-fit comparison data to determine centration and overall proper lens alignment. If, for some reason, a topography image cannot be sent to the lab, describing the centration and completeness of the treatment ring (typically red in color) in a tangential power display is the most useful for the consultant. (Figure 3)

Lens Fit Analysis

Although it is not always perfectly correlated to how the OrthoK lens centers and performs in the closed eye situation, it is essential to assess the lens on the eye with the slit lamp. It can provide the consultant with very valuable information, particularly if design changes are needed at some point in the process. It is common for the OrthoK lens to be decentered slightly with the patient vertical and eyes open. Therefore, it is important to center the lens before assessing the fluorescein pattern manually. Again, a quality photo or video image is worth a thousand words. Suppose you do not have a camera attached to the slit lamp. In that case, there are many adapters available that will allow photography with a standard cell phone, and at times, just taking a photo with the cell phone in your hand through the oculars can be successful. If photography or video is not possible, describe each zone of the fluorescein pattern in detail, including quality and quantity.

For example, describe the treatment zone/central applanation as well defined or poorly defined and provide the width in millimeters. It is also helpful to indicate if the treatment zone is round or oval. (Figure 4) For the alignment curve/zone, describe whether that ring shape alignment is distinct and a full 360° or note indistinct areas of alignment. (Figure 5) Depending on the specific design, the edge can be described as tight, acceptable, or excessive. While the fluorescein description alone does not always warrant a change, these details

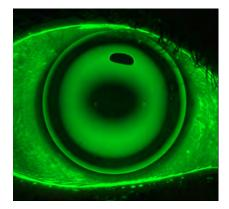

become vital to the consultant's ability to suggest changes in particular zones of the design to improve overall centration and effectiveness when combined with post-treatment topography and acuities.

Refraction and BCVA Data

Along with the obvious baseline refraction and BCVA, it is important to track the refraction throughout the process of OrthoK carefully and have that data on hand when conferring with the consultant. OrthoK patients are somewhat unique in that their post-fit refraction may not produce the expected visual acuity, particularly during the transition period in the first week or two. The cornea may

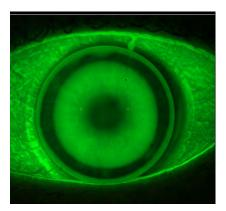

Figure 4: The fluorescein pattern on the left shows a lens with an oval central applanation, and the fluorescein pattern on the right shows a lens with a circular or round applanation.

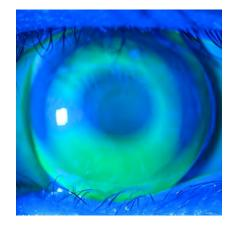

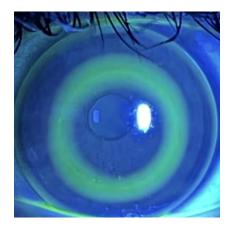

Figure 5: The fluorescein pattern on the left shows an incomplete or indistinct alignment zone with fluorescein bleeding through inferior, while the fluorescein pattern on the right shows 360° of alignment.

It is important to report how many nights the patient has been wearing the current lens and the time of day the refractive data was obtained.

not undergo a perfectly smooth and even flattening within the transition period. Therefore, it is common that the refraction may show more or less myopia than the acuity reflects. In addition, if a small treatment zone is the goal or the patient has a large pupil, some patients may have interference from the peripheral plus power entering their pupil and confounding the refraction. (Figure 6)

The refraction taken in context with the uncorrected visual acuity (UCVA) and

topography image helps the consultant determine if an adjustment is needed to increase or decrease the treatment effect. Refraction over the lens is also helpful in determining if the base/treatment curve is appropriate, so be sure to have patients bring their lenses to all appointments, and if there is a question related to undercorrection or overcorrection, the refraction

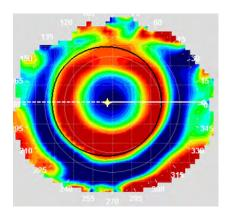

Figure 6: Small treatment zone bringing peripheral plus power well within pupil margin

over the lens can be obtained and shared with the consultant. Lastly, it is important to report how many nights the patient has been wearing the current lens and the time of day the refractive data was obtained.

Summary

Working with a lab consultant to optimize OrthoK can be among the most rewarding experiences for a practitioner or can be quite frustrating. Proper communication is the key to ensuring it is the former. The practitioner must provide in detail what the consultant cannot see and be open to sharing the overall plan and goals for the patient. Teaming up with a consultant provides the opportunity to hone assessment skills, increase design knowledge, and ultimately increase efficiency and success. Let the lab consultant "caddy" be your guide and partner in providing the best outcome possible for your OrthoK patients - you won't regret it! •



BRUCE MORGAN, OD, FAAO, is currently serving as the Executive Director of Research and Clinical Support at Art Optical Contact Lens, Inc. and is a Professor Emeritus at the Michigan College of Optometry at Ferris State University. Dr. Morgan graduated from Northeastern State University College of Optometry in 1987 and completed the residency in Cornea and Contact Lenses at the University of Missouri-St. Louis in 1989. He has taught in the areas of Ophthalmic Optics, Contact Lenses, and Ocular Disease. Dr. Morgan's clinical and research interests include gas permeable contact lenses, keratoconus, and corneal reshaping. He specializes in the design and fitting of orthokeratology lenses for the purpose of non-surgical reduction of myopia and has published research in this area. Dr. Morgan has lectured both nationally and internationally in the area of contact lenses and anterior segment disease.



BETHANY PEEBLES, FAAO, ABOC, NCLE-AC, is the Executive Director of Consultation Services and the Cornea & Contact Lens Resident Program Administrator at Art Optical. She is a 2002 graduate of the Ferris State University Optician program and was NCLE and ABO certified that same year. She obtained NCLE advanced certification in 2005, and she became a Fellow of the American Academy of Optometry in 2018. Bethany has over 20 years of experience as a specialty lens fitter and trainer.

Orthokeratology Patient Management and Follow-Up

By Stephanie Ramdass, OD, MS, MBA, FAAO, FSLS

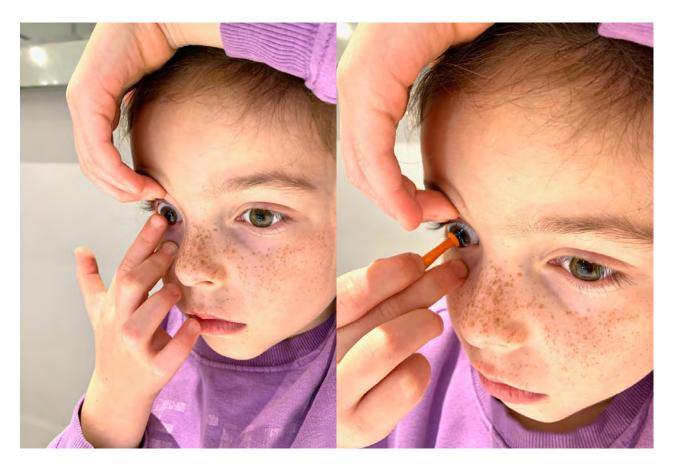

Figure 1. A new OrthoK wearer demonstrates application of her lens onto the center of her cornea.

Figure 2. For some OrthoK wearers, it is easier to remove a lens using a small lens-removal tool after the patient looks in a mirror to confirm the position of the lens on the eye.

here is tremendous skill and clinical time invested when carrying out an orthokeratology (OrthoK) fit. The ensuing processes are of equal importance to the fitting procedure, including the follow-up schedule and instructional review of care and handling steps associated with a newly established OrthoK wearer. Patient management and follow-up can differ depending on the wearer's age and if OrthoK use is prescribed for myopia management or myopia correction.

OrthoK Dispense Day

The fitting and dispensing visits may coincide for a diagnostic

Patients and/or caregivers should be taught OrthoK lens removal with and without the aid of the lens-removal tool.

OrthoK fit. OrthoK lenses taken directly from your fitting set are clean and ready for dispensing; however, they should be evaluated as if they are new each time.

When new OrthoK lenses are dispensed, they should be inspected for smooth edges, cleaned, and conditioned before

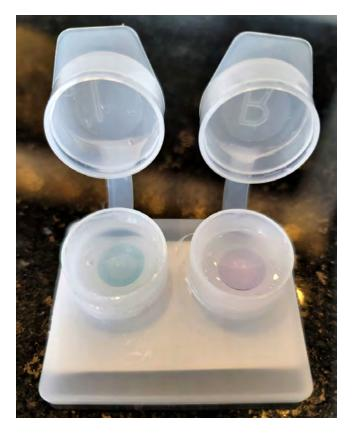

Figure 3. OrthoK lenses are typically manufactured in two different colors to easily identify right vs. left.

application on the eye to optimize the first dispense experience. OrthoK lenses are typically plasma treated in the manufacturing process and will arrive from the lab soaking in solution. The purpose of this solution is to pre-condition the new lenses. Package inserts remind fitters that the lens is non-sterile upon arrival and to clean and condition the lens prior to use. Imperfect surface wetting will decrease the quality of vision for the patient when the lens is worn. If a drop of topical anesthetic was used during the OrthoK fitting visit, try to avoid anesthetic during the dispensing visit to set the patient's expectations for applying the lenses by themselves at home. Also, remind patients that OrthoK lenses are typically manufactured in two different colors (i.e., puRple for the Right eye and bLue for the Left eye) to avoid confusion during the application process. (Figure 3)

For the youngest OrthoK wearers who may need a caregiver to assist with the application at home, it is imperative to teach this individual how to apply the lenses in the office. Demonstrate that a drop of preservative-free lubricant artificial tears or saline can be used to rinse the lenses prior to application, or a drop of this solution can be placed into the bowl of the lenses prior to application. OrthoK lenses should be placed directly on the "center of the colored part of the eye." (Figure 1) If it becomes dislodged and ends up on the sclera, instruct the patient and/or caregiver that the eye should look in the direction of the lens in order to recenter it. Alternatively, a drop of solution on the tip of a small lens-removal tool can be used to safely remove the OrthoK lenses. (Figure 2) Patients and/or caregivers should be taught OrthoK lens removal with and without the aid of the lens-removal tool. Care and handling of the lenses should be carefully reviewed at each visit to ensure safety when wearing lenses.

The follow-up visit schedule is determined, whether empirically or diagnostically fit, after the first night of OrthoK overnight wear. This may fall on the night of dispense day or may be at a suitable future date that will allow the patient to return early the following day for the one-day follow-up visit. Depending on the flexibility of both the caregiver's and the eye care practitioner's schedules, an early morning appointment may have to be booked outside of regular business hours, either earlier than usual or on the weekend, to minimize the time when lenses are worn in an open-eye state.

OrthoK One-Day Follow-up

For any patient, child, or adult, the first overnight wear can be the most challenging part of OrthoK wear. Initial lens awareness is expected. Lenses should be applied just prior to bed, preferably in the bathroom immediately after handwashing. During OrthoK treatment, the patient should get a full night's rest, or at least six to eight hours of sleep, for optimal overnight results.

Ideally, a follow-up examination should occur early the next morning, where the caregiver drives the patient or the patient drives themself to your office. If patients are wearing the OrthoK lenses to the office for their first follow-up visit, an early morning visit minimizes the time when lenses are worn in an open-eye state.

Practitioners often debate the significance of OrthoK treatment zone difference analysis on whether patients wear their OrthoK lenses to their office visit the day after their first night of overnight wear or if they don't. One study assessed the clinical impact of day-one removal of OrthoK.¹ A total of 11 subjects (22 eyes) participated in a randomized, crossover study where they were fit with OrthoK lenses according to the manufacturer's recommendations. During Phase 1, participants wore their OrthoK lenses overnight and removed them at home before their day-one follow-up. These same participants were then washed out of OrthoK wear over a one-to-two week period or until topography maps returned to baseline. Participants resumed treatment again overnight but wore their lenses to the office for the doctor to remove them in-office. When OrthoK lenses were worn to the

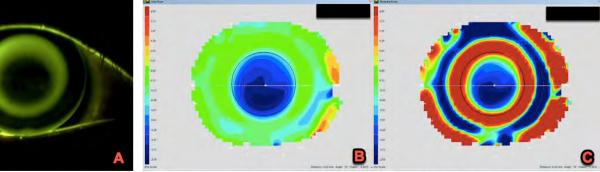

Initial Fitting

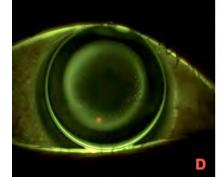

Lenses On Visit

OD - Immediately After Lens Removal In The Office

Figure 4. Imaging shows the contrasting clinical outcome if a patient comes in wearing the OrthoK lens versus removing the lens at home prior to the one-day follow-up visit. The baseline image of the lens on-eye on dispense day (A). Axial (B), and tangential (C) difference maps post removal of the lens at home. Lens on-eye prior to in-office removal at the one-day follow-up visit (D). Axial (E), and tangential (F) difference maps immediately post removal of the lens in office.

office, there was a trend for the corresponding tangential difference maps to appear more oval than circular and show a slight double ring effect. (Figure 4A-F) The treatment zone size typically appeared similar in width irrespective of the treatment phase. However, it was of a greater intensity when lenses were worn to the office.

From this pilot study, it appears that one-day treatment in patients undergoing OrthoK can be assessed the morning after overnight wear shortly after awakening, whether they present to the office wearing their lenses or not. As a clinician, it is essential to remember that assessing the ocular health of patients undergoing OrthoK is of the utmost importance. If a patient is dispensed OrthoK lenses and does not present wearing them once throughout their treatment, you may never see them on the eye again. Patients should be encouraged to bring their OrthoK lenses to every visit.

For older patients who require sharp distance acuity to function throughout the day, it may be beneficial to prescribe daily disposable contact lenses in a descending power sequence to correct their vision until the one-week follow-up where the total treatment effect is nearly complete.² Patients may need additional instruction on the care and handling of the daily disposable lenses as well. Instruct patients to continue with nightly wear of the OrthoK lenses if the dispense day is successful, and schedule them back in one week.

OrthoK Follow-up Schedule

There is no standard protocol for the number of OrthoK follow-ups that must

be carried out. Table 1 provides a suggested sequence of appointments centered around maintaining corneal health and reinforcing best practices for patient care and handling, as these steps should be reviewed at each visit. The various tests at each visit can vary, with axial length measurements included for OrthoK patients undergoing myopia management.

OrthoK Evaluation and Lens-Induced Complications

During scheduled follow-up evaluations, ask patients to bring their OrthoK lenses with them. Always inspect for any lens irregularities that might impact the treatment effect or lead to ocular surface complications. Topography maps compared to baseline results, entering visual acuity, residual refraction, best corrected visual

SUGGESTED SEQUENCE OF APPOINTMENTS

Visit #	Type of Visit	Tests Performed				
1	Fitting Visit	UCVA, R, BCVA, ASE, T, AXL'', OR'				
2	Dispense Visit	OR, BCVA, ASP, ASE, T				
3	One-day Follow-up	tVA, RR, BCVA, ASE, T				
4	One-week Follow-up	tVA, RR, BCVA, ASE, T				
5	One-month Follow-up	tVA, RR, BCVA ASE, T				
6	Three-month Follow-up	RR, ASE, T, AXL ^{**}				
7	Six-month Follow-up	RR, ASE, T, AXL"				
8	Annual Visit + Routine Eye Exam	RR, ASE, T, AXL				

Table 1: UCVA (Uncorrected Visual Acuity); R (Refraction); ASE (Anterior Segment Evaluation); ASP (Anterior Segment Photography); T (Topography); AXL (axial length measurement); *performed during diagnostic fitting; **performed in cases of myopia management

acuity, and staining assessment of the ocular surface are key metrics to monitor treatment effect. Review of care and handling procedures can be done quickly and ensure continued patient compliance and health and safety with overnight OrthoK. If patients are enrolled in a myopia management program in your office, quarterly or biannual ocular biometry measurements are helpful benchmarks to monitor treatment efficacy. (Table 1)

Outside of the suggested follow-up schedule, patients and/or caregivers need access to immediate care, or they need to know how to contact the office or the ECP directly, should problems arise.

Care and Handling

Lens cleaning, disinfection, and handling should be reviewed at each visit. Hygiene, especially handwashing, must be stressed. Lens contamination due to care and handling is the number one risk for complications associated with overnight wear of OrthoK lenses.³ For young patients, establishing care routines is essential to help build consistency. Ask patients and/ or caregivers to take pictures of their care/ handling set-up at home and have them talk through their application, removal, and cleaning steps during follow-up visits. (Figure 5)

Before bed and with clean hands, either a caregiver or patient should remove the OrthoK lenses from the case, one lens at a time. The lens can be rinsed with saline (preferably non-preserved), and then a drop of non-preserved artificial tears can be placed into the bowl of the lens (optional step) and applied. Advise patients not to rub their eyes as this can dislodge the lenses. All solution in the case should be discarded at this time, and the case should be rinsed with saline and allowed to air dry so that it is ready to use again in the morning. Although rare, the lens may fall out or shift while sleeping. If patients wake up in the morning and can see out of each eye, the lenses are correctly in place. After washing their hands, have your patient remove their OrthoK lenses. If they are prone to dryness in the morning, instruct the patient to instill a drop of non-preserved artificial tears into the eye to ensure adequate lens movement before removal with or without the aid of a small lens-remover tool. OrthoK lenses are then disinfected as recommended and placed in the corresponding side of the clean case. Disinfection can be performed with an all-in-one multipurpose GP solution or a hydrogen peroxide-based system.

Back-up/Replacement OrthoK Lenses

It is recommended to have an OrthoK contract in place for each fit. OrthoK is an ongoing process that does not end upon dispense and finalization of lens parameters. Patients and/or caregivers need to understand the responsibilities of an OrthoK wearer and the commitment that goes into year one. This contract should include details regarding a backup pair of lenses, often offered at a discounted rate if a direct duplicate of finalized parameters is ordered and it is within the lab-specified warranty period. Outside of the warranty period, there will be costs associated with broken or replacement lenses. For broken lenses, advise the caregiver/patient that labs want to understand how they broke and often like to keep this information on file. Remind them to take photos of broken lenses and email them to your office for reference. To avoid disrupting the OrthoK treatment process, always encourage patients to have a backup pair. If a wearer has similar topographies and refractive



Figure 5. Patient's OrthoK workstation on the bathroom counter at home.

target correction in both eyes, have the patient bring their remaining OrthoK lens to the office and evaluate if it can be worn on each eye on alternating nights to ensure minimal washout and disruption of daily routines until the new lenses arrive.

Annual Management Fees and/or Re-Fit Protocol

At the one-year mark, patients will require an annual exam to ensure that complete ocular health is assessed. An annual management fee can be applied to cover your chair time costs for ongoing OrthoK assessment in year two. This fee may include follow-up visits for the remainder of year two, or it can be independent with subsequent OrthoK follow-ups invoiced à la carte.

The treatment effect of OrthoK lenses may deteriorate as the lenses get older, thus the ECP should recommend that a replacement pair be ordered at this time. A higher than expected residual refraction measured at the one-year visit can easily be remedied with a new set of OrthoK lenses in the habitual parameters. If necessary, a re-fit may be required if a wearer has discontinued lens wear on their own (minimum of three weeks), if lens wear is no longer comfortable, or if the treatment effect is significantly off from the expected outcome. •



STEPHANIE RAMDASS, OD, MS, MBA, FAAO, FSLS, is in clinical practice in the Toronto, Peel, and Halton regions of Ontario, Canada, and is Adjunct Faculty at the Michigan College of Optometry. She graduated from the Inter American University of Puerto Rico School of Optometry and completed a Cornea and Contact Lens Residency at the Michigan College of Optometry (MCO). While at MCO, she also completed a clinical research fellowship at its Vision Research Institute and obtained her MBA degree with a focus on project management. She is a member of the Ontario Association of Optometrists, fellow of the American Academy of Optometry, and a member of the Scleral Lens Education Society. She is also a committee member, contributing author, and Ambassador for the International Myopia Institute.

¹ Swanholm A, Ramdass S, Norman, C. <u>Clinical Impact of Day-One Removal of Orthokeratology Contact Lenses</u> (DORO). Poster presented at Vision By Design. 2017.

² Soni PS, Nguyen TT, Bonanno, J. <u>Overnight Orthokeratology: Refractive and Corneal Recovery After Discontinuation of Reverse-Geometry Lenses</u>. Eye Contact Lens. 2004. Oct;30(4): 254–262.

³ Liu YM, Xie P. The Safety of Orthokeratology-A Systematic Review. Eye Contact Lens. 2016 Jan;42(1):35-42

Managing Orthokeratology Complications

By Stephanie Fromstein, OD, and Bruce Koffler, MD

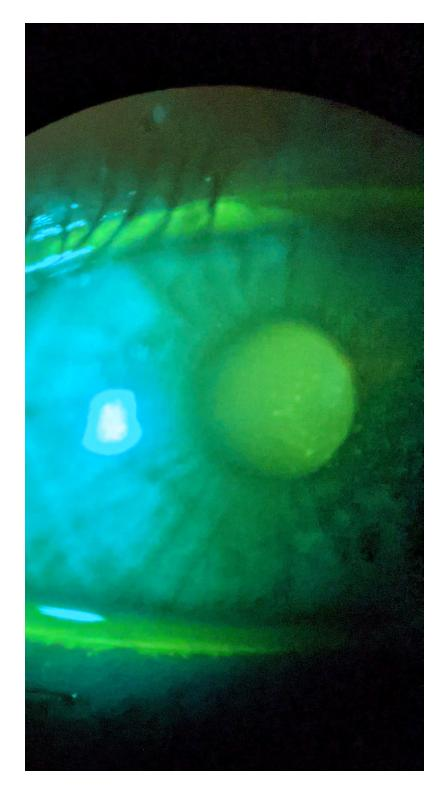

hen discussing the management of orthokeratology (OrthoK) complications, it is necessary to note that overnight wear of these lenses has been shown to be both safe and effective in the management of myopia.¹ This is reflected by a body of evidence from hundreds of publications strongly indicating the safety of this technique in both children and young adults.^{2,3} Also true, however, is that introducing any contact lens into the ocular environment changes the physiological and pathological milieu, with studies reflecting that up to 29% of OrthoK lens wearers will experience some form of adverse event.4 In following the literature, the vast majority of these events are mild, transient, and reversible, with the incidence of severe complications with OrthoK clocking in at 4.0-6.9%.5 Factors associated with increased risk of complications were high myopia, younger age, and allergic conjunctivitis, with only high myopia being significant.4

Many patient (or perhaps more accurately, parental) concerns on the safety of OrthoK stem from a relatively sizeable and significant outbreak of microbial keratitis across several countries in the early 2000s.⁶ Comprised predominantly of acanthamoeba infections, these outbreaks were found to be secondary to

Central staining after orthokeratology lens removal.

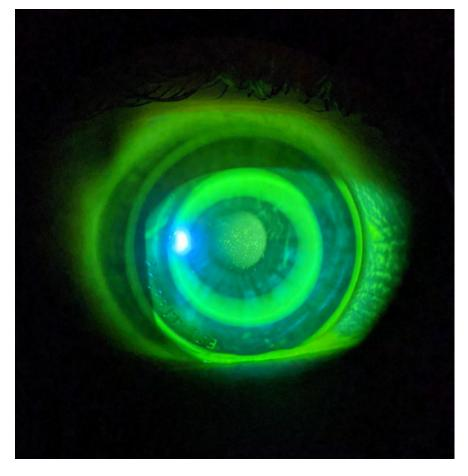

Central staining as viewed underneath orthokeratology lens with fluoroscein instilled.

improper lens care, as well as the use of contaminated tap water for lens cleaning and storage.2 With improved protocols and care compliance, rates of microbial keratitis have steadily declined such that OrthoK no longer appears to present increased risk compared to the same overnight wear pattern of our more established silicone hydrogel contact lenses.7 Furthermore, the risks of this technique must be weighed not only against the other myopia management tools in our toolbox - including multifocal contact lenses and atropine - but should also be balanced with the inherent risk of doing nothing, as the deleterious effects of high or even moderate amounts of myopia have been well established.⁴ With this in mind, here are the potential complications and the techniques for their management.

Corneal Staining

By far, the most common complication of OrthoK is damage to the ocular surface in the form of corneal staining.^{8,9} Up to 29% of wearers will experience some corneal staining, primarily mild or moderate (up to a Grade 2 on the Efron scale).^{2,4,10} Myriad etiologies may cause this, including thinning of the central corneal epithelium, improper OrthoK fitting, corneal hypoxia, hypersensitivity to cleaning and disinfecting solution, mechanical abrasion caused by the buildup of protein deposits on the back surface, binding, and/or incorrect removal of a bound lens in the morning.¹¹

Given the multitude of etiologies and the relative ubiquity of staining complications, it is helpful to examine the staining pattern to help narrow down the source.² A diffuse staining pattern often points to The most common complication of OrthoK is damage to the ocular surface in the form of corneal staining.

a more generalized underlying condition such as lid conditions, preservative sensitivity, or dry eye. Peripheral indentation rings may denote a tight or immobile OrthoK fit. A central staining pattern is often associated with binding. OrthoK alters both the viscosity and thickness of the post-lens tear film, which can, in the absence of adequate movement and tear exchange, make the lens more adherent to the cornea upon awakening.2 Lens removal of an adherent lens may lead to unintentional sloughing of a few epithelial cells leading to central staining that may be associated with symptoms of pain, discomfort, and/or redness. Lid and negative hydraulic pressure have also been implicated in this effect, which may be why the effect tends to be more pronounced in higher myopes who tend to have a tighter fitting lens.² Lens deposits (especially protein) can also lead to increased lens binding. The result is mild staining or a superficial abrasion upon lens removal.

When managing staining with OrthoK wear, anything more significant than a Grade 2 on the Efron scale should signal that the patient temporarily discontinue OrthoK wear to avoid more serious adverse events such as a deeper abrasion or a corneal ulcer. Initiate treatment of moderate to severe staining with an age-appropriate broad-spectrum topical antibiotic and lubrication with artificial tears. Advise patients to stay out of the lenses until resolution. If the presumed etiology is an issue with fit, modification to encourage movement and tear exchange should be employed; this most often involves flattening of the tertiary and/or peripheral curves to loosen the lens on the eye. Recommend that patients use a lubricating solution (in the form of an artificial tear or a gas permeable conditioning solution) upon application and before removal to ensure the lens is mobile. Given the more detrimental effects on higher myopes, consider partial correction in recalcitrant cases. If the staining is central and acquired after several months of wear, cleaning with an in-office cleaning solution to remove deposits resolves a great many of these cases and can lengthen the lifespan of a well-fitting lens. Examination of lens fit, staining pattern, and detailed case history can help point in the direction of the correct etiology and management option.

Dry Eye

As mentioned, OrthoK wear impacts tear components, with the tear film all but guaranteed for disruption by the foreign entity. This leads to increased evaporation and thinning of the tear film.8 Incomplete blinking may further exacerbate this tear disruption, though this effect is minimized as patients wear OrthoK with their eyes primarily closed. Incomplete nighttime eyelid closure must also be checked. While there can be initial excessive tearing,¹⁷ basal tear secretion tends to decrease over time along with decreased corneal sensitivity. All of which is to say that OrthoK can lead to contact lens dryness and discomfort, as reflected in an increased Ocular Surface Disease Index (OSDI) after six months of wear.17 In patients wearing

OrthoK, it is thus prudent to monitor both signs and symptoms of dry eye and treat each accordingly. Treatment involves the staged approach to management and treatment outlined in the <u>TFOS DEWS II</u> <u>report</u>. Most pediatric OrthoK patients find significant relief in signs and symptoms with Stage I therapy, including ocular lubricants, lid hygiene, warm compresses, and identifying possible dietary and medicinal modifications that may be beneficial. Some of these treatment strategies can and should be employed before ever fitting the

Children with allergic conjunctivitis are more likely to develop myopia sooner than children without it.

patient in lenses, especially where the patient has significant signs or symptoms of dry eye on initial examination. Providing potential OrthoK patients with a dry eye survey at their consultation can help direct your evaluation and therapy appropriately, as well as monitor for exacerbations with lens wear.

Allergic Conjunctivitis

One can hardly speak about dry eye without noting the association of allergic conjunctivitis. This association is especially unfortunate because their respective management can be counterproductive (e.g., allergy medications notoriously dry out the ocular surface). However, the underlying inflammation in both conditions makes the association less surprising. It creates a role for anti-inflammatory therapy in the form of high-level topical steroids or lower-acting immune modulators in managing both conditions.

The association of OrthoK with allergic conjunctivitis does, however, seem to go a little deeper. Children with allergic conjunctivitis are more likely to develop myopia sooner than children without it.18 In a chicken-or-egg discussion reminiscent of keratoconus, the question becomes whether there is a mechanical component to myopia (due to eye rubbing), or conversely, whether patients with atopy are also predisposed to nearsightedness. Regardless of the what-came-first debate, however, a need to properly manage allergies, especially in the context of myopia development or myopia progression, seems to be a clear-cut conclusion. Treatment at a minimum should include a topical antihistamine/mast-cell stabilizer in patients with signs or symptoms of ocular allergy. Given the crossover with dry eye, also recommend an artificial tear, which may be chilled in the refrigerator to provide cooling relief. Severe cases of atopy should discontinue lens wear and be managed with the aforementioned therapy plus a topical steroid. Patients should be aware that it may be several months before they can return to OrthoK wear and should be offered alternative means of refractive correction.

Infectious Keratitis

A more serious concern of OrthoK is microbial or infectious keratitis,^{2,12} as the overnight ocular ecosystem allows for concentration and proliferation of the normally unproblematic lid flora.^{2,13} The risk of microbial keratitis in OrthoK is similar to that of other overnight wear modalities and has been reported between 4.0 and 13.0/10,000 patient years of wear.⁶ Pseudomonas and acanthamoeba are the most common keratitis-causing culprits,14 though serratia, fungal infections, staphvlococcus, and nocardia infections are also reported in the literature.15 Given that these ocular occupants traditionally do not cause issues, it follows that some other process is likely diminishing corneal epithelial cells defenses - be it mechanical or hypoxic - predisposing them to infectious invasion.13 Bacterial keratitis should be managed with an in-office loading dose and subsequent therapeutic dose of a broad-spectrum antibiotic in addition to hourly lubrication. Consider cycloplegia as well to improve comfort. Central or vision-threatening ulcers should be cultured before treatment is initiated; if this technique is not available at your practice, immediately refer the patient, especially in the case of pediatric keratitis. Refer any treated ulcer that does not improve as expected to a corneal specialist, as it may be a fungal or acanthamoeba infection.

Acanthamoeba keratitis is not only the most severe adverse event associated with OrthoK lens wear,6 but it is also significantly overrepresented in the literature. OrthoK wearers represent only 1% of the vision correction population, while 13% of acanthamoeba cases have a history of OrthoK wear.¹⁶ Thus, while rare, OrthoK appears to be a notable risk factor in the development of this sight-threatening condition. Given this over-representation, early diagnosis of these patients, who often have ocular pain that far exceeds their limited clinical findings, is critical in getting the patient timely care and preventing visual loss. When treatment of OrthoK-related keratitis does not respond as anticipated to therapy, acanthamoeba should be high on your differential diagnosis, and an appropriate referral should be made immediately.

Risk factors for acanthamoeba keratitis

are: wearing OrthoK, sleeping while wearing lenses, and topping off lens solution. While the first two are non-negotiable given this type of lens treatment, the importance of proper lens care in minimizing this significant complication is clear. Repeatedly educate patients about how to properly care for their lenses. This includes cleaning with appropriate solutions, avoiding tap water in any stage of the lens cleaning process, proper cleaning, replacing the lens case (often a breeding ground culprit), and using a new solution every day. Write and reiterate instructions, and verify compliance with case history at each visit. Given the association of acanthamoeba infections with poor lens care, as the old adage goes: an ounce of prevention is worth a pound of cure; investment in patient education on proper lens care can reduce or eliminate the risk of this severe complication.

Benign "Complications"

Finally, there are several benign "complications" noted on clinical examination of our OrthoK patients. These include an iron ring thought to be associated with tear stagnation (similar to a Fleischer ring in keratoconus), which is heavily correlated to the length of treatment.15 Anecdotally, virtually every patient who has been wearing OrthoK lenses for a year or more will have this finding, which is best seen with the cobalt blue filter. Fibrillary white lines may also be observed in the sub-basilar plexus, which are thought to represent prominent nerve fibers, and which require no treatment.^{15,19} Photo documentation may be valuable for monitoring these benign findings over time.

Long-term Considerations

Long term, there appear to be minimal changes in pertinent measurements after discontinuation of therapy. There is no

significant change in epithelial or corneal thickness, endothelial or morphological features, as well as other corneal biomechanical properties.2,21 No observable impact on meibomian gland structure after two years of lens wear has been noted.17 There is an increased but transient change in higher-order aberrations,22 much like you would observe in refractive surgery.15 Even eight weeks or more after discontinuing OrthoK wear, there is a mild hyperopic shift23 and increased corneal toricity/refractive astigmatism.15,24 This is due to a lingering flattening of the flat meridian. As with other complications of OrthoK, this effect is more pronounced in higher myopes, patients who start wear earlier, and those with a longer course of treatment.24

Conclusion

Overall, the complications of OrthoK are relatively minor with well-established treatment protocols. Clinical skills can help to minimize these risks by ensuring a healthy ocular surface before treatment and an ideal fit. Clinical diligence in terms of written instructions, care and compliance, and routine follow-up is also invaluable. In doing so, the conscientious practitioner allows for observing complications early and managing them appropriately. While OrthoK does introduce risk factors that other myopia control modalities do not, adverse events tend to be mild. Many would argue these risk factors and adverse events are outweighed by the benefits of a well-established and trusted myopia control technique. OrthoK lens use must be selected with an eye both to appropriate patient (and parent) selection and viable alternatives given the specific situation. If OrthoK is the best approach to your patient, forge ahead with the confidence that you have chosen a safe and effective means of myopia control.



STEPHANIE FROMSTEIN, OD, completed her residency in cornea and contact lens at the Illinois College of Optometry, where she then stayed on faculty and is currently an Associate Professor. She works in clinical and didactic education in the contact lens, ocular disease, and urgent care services. She is also the residency coordinator for the cornea and contact lens residency program. Dr. Fromstein has several publications on the topics of contact lens, dry eye, and anterior segment disease, and is a guest contributor in *Review of Optometry*. She has served as a clinical investigator for studies involving specialty lenses and has a special research interest in myopia control. She is a fellow of the American Academy of Optometry, and a member of the Contact Lens Section of the American Optometric Association.



BRUCE KOFFLER, MD, attended Georgetown University School of Medicine, and he completed his internship, residency, and Fellowship in Corneal Transplants and Infectious Eye Disease at the Georgetown Center for Sight. He became an Associate Professor at the University of Kentucky in 1979, and during his time there, he established the Lions Eye Bank. In 1983, Dr. Koffler opened his private practice, the Koffler Vision Group. He continues to specialize in corneal diseases, corneal transplants, contact surgery, LASIK, glaucoma, orthokeratology, myopia control, and infectious diseases of the eye. Dr. Koffler serves as the President of the International Medical Contact Lens Council (IMCLC), and he helps to organize the symposium for the World Ophthalmology Congress (WOC). He also serves as the International Director for the Contact Lens Association of Ophthalmology (CLAO), and he is a Board Member for the American Association of Orthokeratology and Myopia Control (AAOMC) and the International Academy of Orthokeratology and Myopia Control. He travels nationally and internationally for various speaking engagements for the organizations he represents. Dr. Koffler was honored by his peers as the Best Doctor in America designation and was most recently awarded the Senior Leadership Award for the American Academy of Ophthalmologists.

- 1 Mika, R., et al., Safety and efficacy of overnight orthokeratology in myopic children. Optometry, 2007. 78(5): p. 225-31.
- 2 Liu, Y.M. and P. Xie, The Safety of Orthokeratology--A Systematic Review. Eye Contact Lens, 2016. 42(1): p. 35-42.
- 3 Hiraoka, T., et al., Safety and efficacy following 10-years of overnight orthokeratology for myopia control. Ophthalmic Physiol Opt, 2018. 38(3): p. 281-289.
- 4 Hu, P, et al., The safety of orthokeratology in myopic children and analysis of related factors. Cont Lens Anterior Eye, 2021. 44(1): p. 89-93.
- 5 Li, S.M., et al., Efficacy, Safety and Acceptability of Orthokeratology on Slowing Axial Elongation in Myopic Children by Meta-Analysis. Curr Eye Res, 2016. 41(5): p. 600-8.
- 6 Bullimore, M.A. and L.A. Johnson, Overnight orthokeratology. Cont Lens Anterior Eye, 2020. 43(4): p. 322-332.
- 7 Bullimore, M.A., L.T. Sinnott, and L.A. Jones-Jordan, The risk of microbial keratitis with overnight corneal reshaping lenses. Optom Vis Sci, 2013. 90(9): p. 937-44.
- 8 Craig, J.P., et al., <u>The TFOS International Workshop on Contact Lens Discomfort: report of the contact lens interactions with the tear film subcommittee</u>. Invest Ophthalmol Vis Sci, 2013. 54(11): p. TFOS123-56.
- 9 Walline, J.J., M.J. Rah, and L.A. Jones, The Children's Overnight Orthokeratology Investigation (COOKI) pilot study. Optom Vis Sci, 2004. 81(6): p. 407-13.
- 10 Li, J., P. Dong, and H. Liu, Effect of Overnight Wear Orthokeratology Lenses on Corneal Shape and Tears. Eye Contact Lens, 2018. 44(5): p. 304-307.
- 11 Chan, B., P. Cho, and S.W. Cheung, Orthokeratology practice in children in a university clinic in Hong Kong. Clin Exp Optom, 2008. 91(5): p. 453-60.
- 12 Sun, X., et al., Infectious keratitis related to orthokeratology. Ophthalmic Physiol Opt, 2006. 26(2): p. 133-6.
- 13 Boost, M.V. and P. Cho, Microbial flora of tears of orthokeratology patients, and microbial contamination of contact lenses and contact lens accessories. Optom Vis Sci, 2005. 82(6): p. 451-8.
- 14 Watt, K. and H.A. Swarbrick, Microbial keratitis in overnight orthokeratology: review of the first 50 cases. Eye Contact Lens, 2005. 31(5): p. 201-8.
- 15 Van Meter, W.S., et al., <u>Safety of overnight orthokeratology for myopia: a report by the American Academy of Ophthalmology</u>. Ophthalmology, 2008. 115(12): p. 2301-2313 e1.
- 16 Scanzera, A.C., E.Y. Tu, and C.E. Joslin, Acanthamoeba Keratitis in Minors With Orthokeratology (OK) Lens Use: A Case Series. Eye Contact Lens, 2021. 47(2): p. 71-73.
- 17 Wang, X., et al., <u>The Influence of Overnight Orthokeratology on Ocular Surface and Meibomian Gland Dysfunction in Teenagers with Myopia</u>. J Ophthalmol, 2019. 2019: p. 5142628.
- 18 Wei, C.C., et al., Allergic Conjunctivitis-induced Retinal Inflammation Promotes Myopia Progression. EBioMedicine, 2018. 28: p. 274-286.
- 19 Bron, A.J., Superficial fibrillary lines. A feature of the normal cornea. Br J Ophthalmol, 1975. 59(3): p. 133-5.
- 20 Hiraoka, T., et al., Influence of overnight orthokeratology on corneal endothelium. Cornea, 2004. 23(8 Suppl): p. S82-6.
- 21 Stillitano, I., et al., Stability of wavefront aberrations during the daytime after 6 months of overnight orthokeratology corneal reshaping. J Refract Surg, 2007. 23(9): p. 978-83.
- 22 Kobayashi, Y., et al., <u>Reversibility of effects of orthokeratology on visual acuity, refractive error, corneal topography, and contrast sensitivity</u>. Eye Contact Lens, 2008. 34(4): p. 224-8.
- 23 Chen, Z., et al., Increased Corneal Toricity after Long-Term Orthokeratology Lens Wear. J Ophthalmol, 2018. 2018: p. 7106028.

Help Patients Live Life to the MAX With the Next Generation

of Ortho-K Lenses

Euclid MAX^{™*} delivers outstanding material characteristics with proven Euclid designs.

- 87% FIRST FIT SUCCESS**
- Excellent Wettability
- 180 DK, the highest of any US overnight Ortho-K brand
 Lens Stability

Each Euclid Ortho-K lens is specifically designed for the individual patient's eyes.

No trial set required.

ASK ABOUT OUR 100% Satisfaction GUARANTEE!

For more information or to order now 1.800.477.9396 • sales@euclidsys.com

EuclidSys.com | GetEuclidCertified.com



Euclid

*Euclid MAX Toric is available for patients with corneal elevation differences
** Based on internal data

Combination Therapy: Orthokeratology + Low-Dose Atropine^{*}

Monica Jong, PhD, BOptom

rthokeratology (OrthoK) is a clinical technique that uses specially designed rigid corneal lenses worn overnight to reshape the cornea, which leads to central flattening and midperipheral steepening, temporarily reducing or eliminating refractive error during the daytime.¹ OrthoK has also been reported to be one of the most effective nondrug treatments for myopia control and is thought to slow myopia by providing myopic defocus to the peripheral retina.² It can slow axial elongation on average 0.25 to 0.27 mm over two years.³⁻⁵

Atropine is a non-selective muscarinic antagonist, and receptors are found throughout the eye, including the ciliary body, retina, and sclera.⁶ The mechanism by which atropine slows eye growth is not known. Atropine has a dose-response relationship, with high concentrations resulting in a greater slowing in axial elongation and an increase in adverse effects such as photophobia, near accommodation loss, and pupil dilation.⁷ Low-dose atropine

at 0.01% concentration has been used most widely to slow myopia progression, but the recent LAMP study confirmed suspicions that 0.01% atropine is not effective in slowing axial elongation, and that 0.025% and 0.05% are better clinically with little rebound and adverse effects.⁸⁻¹⁰ Over three years of treatment, the dose-response was evident with axial elongation on average 0.50 ± 0.40 mm, 0.74 ± 0.41 mm, and 0.89 ± 0.53 mm for 0.05%, 0.25%, and 0.01% atropine, respectively.¹⁰ The corresponding increase in spherical equivalent refractive error was $-0.73\pm1.04D$, $-1.31\pm0.92D$, and $-1.60\pm1.32D$ for 0.05%, 0.025%, and 0.01% low-dose atropine, respectively. The limited studies examining combination therapy have been mainly OrthoK with the addition of 0.01% atropine.

Although 0.01% monotherapy is not clinically effective alone, when used in combination with OrthoK, early studies report enhanced treatment effect compared with OrthoK alone.¹¹ One school

	Exp	perime	ntal		Contro	ι							
Study or Subgroup	Mean	SD	Total	Mean	SD	Total	Weight %	Mean Difference IV, Random, 95% Cl	I		an differe Indom, 9		
Kinoshita N et al., 2018	0.09	0.12	20	0.19	0.15	20	18.5	-0.10 [-0.18, -0.02]			•		
Tan Q et al., 2019	-0.05	0.05	30	-0.02	0.03	34	28.7	-0.03 [-0.05, -0.01]					
Shi M., 2018	0.12	0.07	31	0.22	0.08	33	26.7	-0.10 [-0.14, -0.06]					
Shi Y., 2017	0.11	0.09	47	0.25	0.11	47	26.1	-0.14 [-0.18, -0.10]					
TOTAL (95% CI)			128				100.0	-0.09 [-0.15, -0.03]	I		•		
Heterogeneity	y: $T^2 = 0$.	00, X ² =	28.34,	df = 3 (<i>p</i>	< 0.000	001); <i>1</i> ² =	89%						
Test for overa	all effect	: Z = 3.0)) (<i>p</i> = 0).003)					-4	-2	0	2	4
									0	K + atropi	ine	ОК	

Figure 1. Forest plot of the comparison of change in axial length (AL). Orthokeratology = OK; confidence interval = CI. Adapted from Wang et al. 2021.¹⁵

*considered off-label use for myopia control in many parts of the world

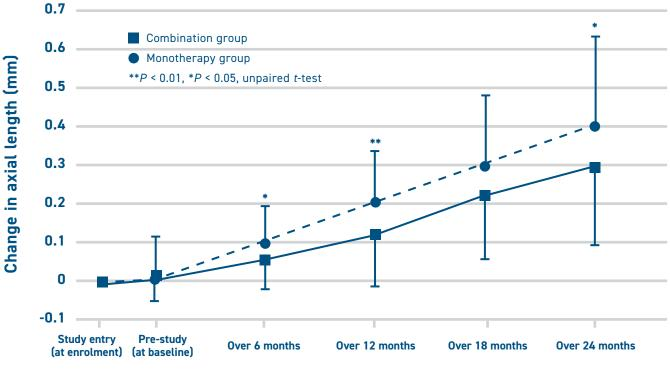

Duration of study

Figure 2: The change in axial length in OK and 0.01% atropine combination group versus OK-only group adapted from Kinoshita et al.¹²

of thought is that the slight pupil dilation from the low-dose atropine enhances the effect of the myopic defocus reaching the peripheral retina, or that higher order aberrations play a role.^{12–14} The underlying mechanisms are still not well understood and remain subject to further research.

Research Studies in OrthoK Combined with 0.01% Low-Dose Atropine

To date, there are a limited number of studies of relatively short duration reporting the efficacy of combination therapy. Figure 1 shows the results of the recent meta-analysis by Wang et al.,¹⁵ which examined combined OrthoK with 0.01% atropine, and which included four prospective randomized studies with a total of 267 children with myopia between -0.50D to -6.00D, ranging in age from 6 to 16 years old from Hong Kong, China, and Japan. The studies were one to twelve months in duration.¹⁵ The control group for the studies were OrthoK alone. Overall, Wang et al.¹⁵ reported that the mean axial length of the 128 subjects in the combination therapy had statistically significantly reduced elongation by 0.09 mm after one year of treatment. (Figure 1)

The longest combination study to date was by Kinoshita et al.,¹² a study that enrolled 80 Japanese children aged 8 to 12 years with a spherical equivalent of -1.00D to -6.00D. A total of 73 subjects completed two years in the study. Axial length increase was less in the combination therapy group (0.29 ± 0.20 mm) versus the monotherapy group on average (0.40 ± 0.23 mm). (Figure 2)¹⁶ The difference was statistically significant. The enhanced treatment efficacy was seen to reduce from approximately 50% to 30% at the end of the first year to the end of the second year.

In a sub-group analysis, Kinoshita et al.¹² found that combination therapy achieved better slowing in axial elongation in those with lower initial myopia and was not linked to age. This effect has not been observed in other prospective¹⁷ or retrospective^{18,19} combination studies, which had slightly different age and refractive error ranges.

Adverse Effects

The most commonly seen adverse effects were mild corneal staining and conjunctivitis. Less frequent were: central corneal staining, mainly related to OrthoK lens wear; mild photophobia outdoors in those undergoing combination therapy; corneal infiltration; and mild superficial punctate keratopathy.¹⁵ No significant changes in uncorrected distance visual acuity, intraocular pressures, and corneal epithelial cell density have been reported.¹⁵

There is a slight risk of microbial keratitis with overnight OrthoK wear.²⁰ Thus, carefully monitoring pediatric patients is important, including reinforcing hygiene, such as handwashing, cleaning OrthoK lenses, safe storage of OrthoK lenses, and regular replacement of OrthoK lenses.²¹ To date, rebound in myopia progression with combination treatment has yet to be studied. One way of reducing the potential for rebound is to continue myopia management into the late teens or early adulthood when there is less risk of myopia progression.²²

Conclusion

Short-term studies suggest that the addition of 0.01% atropine to OrthoK

enhances the treatment effect in myopia control,¹⁵ and only one study has reported two-year results so far.¹² All the studies have been conducted in East Asian children. More studies are required to understand the responses of other ethnicities to combination therapy, the longterm safety and efficacy, the mechanism of action, and any potential rebound effect. Take care with formulation to ensure stability of the atropine. Consider

higher concentrations to optimize the balance between treatment efficacy and side effects. Nonetheless, early evidence suggests that adding 0.01% atropine to OrthoK enhances treatment efficacy compared with OrthoK alone. Assessing the benefits of myopia management versus the risks,²³ combination therapy could be considered if monotherapy is not effective in pediatric patients with progressing myopia.²²•



MONICA JONG, BOPTOM, PHD, Global Director of Professional Education - Myopia, Johnson and Johnson Vision, Honorary Fellow, School of Optometry and Vision Science, UNSW, Sydney, Australia. Dr. Monica Jong was recently appointed as the Global Director of Professional Education, Myopia at Johnson & Johnson Vision. She was previously the Executive Director of the International Myopia Institute, where she led education and awareness initiatives to bring consensus to the field of myopia management by bringing together leading researchers, clinicians, educators, and public health experts to develop evidence-based information for eye care practitioners, policy-makers, and educators. Dr. Jong has published many peer-reviewed articles, co-authored the WHO report on myopia and high myopia, and regularly speaks at scientific and practitioner meetings.

- 1 Swarbrick HA. Orthokeratology review and update. Vol. 89, Clinical and Experimental Optometry. 2006. p. 124–43.
- 2 J H, D W, Q W, C M, I F, H C, et al. Efficacy Comparison of 16 Interventions for Myopia Control in Children: A Network Meta-analysis. Ophthalmology [Internet]. 2016 Apr 1 [cited 2021 Jul 15];123(4):697–708.
- 3 Si JK, Tang K, Bi HS, Guo DD, Guo JG, Wang XR. Orthokeratology for Myopia Control: A Meta-analysis. Optom Vis Sci [Internet]. 2015;92(3):252-7.
- 4 Sun Y, Xu F, Zhang T, Liu M, Wang D, Chen Y, et al. Orthokeratology to Control Myopia Progression: A Meta-Analysis. PLOS ONE [Internet]. 2015 Apr 9 [cited 2021 Jul 15];10(4):e0124535.
- 5 Li SM, Kang MT, Wu SS, Liu LR, Li H, Chen Z, et al. Efficacy. Safety and Acceptability of Orthokeratology on Slowing Axial Elongation in Myopic Children by Meta-Analysis. Current Eye Research. 2016 May 3;41(5):600–8.
- 6 Yam JC, Edin F, Li FF, Zhang X, Tang SM, Yip BHK, et al. <u>Two-Year Clinical Trial of the Low-Concentration Atropine for Myopia Progression (LAMP) Study Phase</u> <u>2 Report</u>. Ophthalmology [Internet]. 2020;127(7):910–9. Available from: https://doi.org/10.1016/j.ophtha.2019.12.011
- 7 Chia A, Chua WH, Cheung YB, Wong WL, Lingham A, Fong A, et al. <u>Atropine for the treatment of childhood Myopia: Safety and efficacy of 0.5%, 0.1%, and 0.01% doses (Atropine for the Treatment of Myopia 2)</u>. Ophthalmology. 2012 Feb;119(2):347–54.
- 8 Yam JC, Zhang XJ, Zhang Y, Wang YM, Tang SM, Li FF, et al. <u>Three-Year Clinical Trial of Low-concentration Atropine for Myopia Progression (LAMP) Study:</u> <u>Continued Versus Washout</u>. Phase 3 Report. Ophthalmology [Internet]. 2021 Oct;
- 9 Yam JC, Li FF, Zhang X, Tang SM, Yip BHK, Kam KW, et al. <u>Two-Year Clinical Trial of the Low-Concentration Atropine for Myopia Progression (LAMP) Study:</u> <u>Phase 2 Report</u>. Ophthalmology [Internet]. 2020 Jul 1 [cited 2021 May 21];127(7):910–9.
- 10 Yam JC, Zhang XJ, Zhang Y, Wang YM, Tang SM, Li FF, et al. <u>Three-Year Clinical Trial of Low-Concentration Atropine for Myopia Progression Study: Continued Versus Washout</u>. Ophthalmology. 2021 Oct 7;S0161-6420(21)00745-4.
- 11 Wang S, Wang J, Wang N. Combined Orthokeratology with Atropine for Children with Myopia: A Meta-Analysis. Ophthalmic Research. 2021;64(5):723–31.
- 12 Kinoshita N, Konno Y, Hamada N, Kanda Y, Shimmura-Tomita M, Kaburaki T, et al. Efficacy of combined orthokeratology and 0.01% atropine solution for slowing axial elongation in children with myopia: a 2-year randomised trial. Scientific Reports. 2020 Dec 1;10(1).
- 13 Little JA, McCullough SJ, Breslin KMM, Saunders KJ. <u>Higher order ocular aberrations and their relation to refractive error and ocular biometry in children</u>. Investigative Ophthalmology and Visual Science. 2014 Jul 15;55(8):4791–800.
- 14 Martinez AA, Sankaridurg PR, Naduvilath TJ, Mitchell P. Monochromatic aberrations in hyperopic and emmetropic children. Journal of Vision. 2009 Jan 20;9(1).
- Wang S, Wang J, Wang N. <u>Combined Orthokeratology with Atropine for Children with Myopia: A Meta-Analysis</u>. Ophthalmic Research. 2021 Sep 1;64(5):723–31.
 Kinoshita N, Konno Y, Hamada N, Kanda Y, Shimmura-Tomita M, Kaburaki T, et al. <u>Efficacy of combined orthokeratology and 0.01% atropine solution for slowing axial elongation in children with myopia: a 2-year randomised trial</u>. Scientific Reports. 2020 Dec 1;10(1).
- 17 Tan Q, Ng AL, Cheng GP, Woo VC, Cho P, Kong H, et al. <u>Combined Atropine with Orthokeratology for Myopia Control: Study Design and Preliminary Results.</u> 2019 [cited 2019 Oct 24];
- 18 Wan L, Wei CC, Chen CS, Chang CY, Lin CJ, Chen JJY, et al. <u>The synergistic effects of orthokeratology and atropine in slowing the progression of myopia</u>. Journal of Clinical Medicine. 2018 Sep 7;7(9).
- 19 Chen Z, Zhou J, Xue F, Qu X, Zhou X. <u>Two-year add-on effect of using low concentration atropine in poor responders of orthokeratology in myopic children</u>. British Journal of Ophthalmology. 2021 Mar 11;bjophthalmol-2020-317980.
- 20 Bullimore MA, Sinnott LT, Jones-Jordan LA. <u>The risk of microbial keratitis with overnight corneal reshaping lenses</u>. Optom Vis Sci [Internet]. 2013;90(9):937–44. Available from: http://www.ncbi.nlm.nih.gov/pubmed/23892491
- 21 Vincent SJ, Cho P, Chan KY, Fadel D, Ghorbani-Mojarrad N, González-Méijome JM, et al. CLEAR Orthokeratology. Contact Lens and Anterior Eye. 2021 Apr 1;44(2):240–69.
- 22 Jonas JB, Ang M, Cho P, Guggenheim JA, He MG, Jong M, et al. IMI prevention of myopia and its progression. Investigative Ophthalmology and Visual Science. 2021;62(5):8–10.
- 23 Bullimore MA, Ritchey ER, Shah S, Leveziel N, Bourne RRA, Flitcroft DI. The Risks and Benefits of Myopia Control. Ophthalmology. 2021 Nov;128(11):1561-1579.

Managing the Business of Orthokeratology

By Azinda Morrow, OD, FAAO

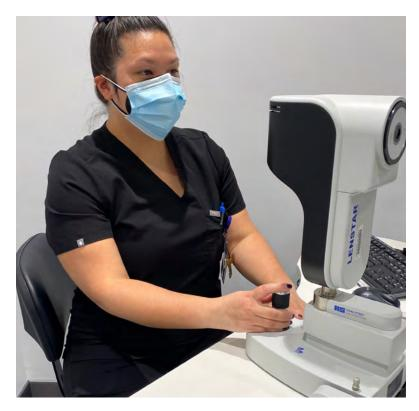

Myopia progression is best assessed by axial length measurements using an optical biometer.

rthokeratology (OrthoK) is an incredibly rewarding and creative niche of myopia management patient care, and it is growing ever more popular in today's optometric community. Ultimately, incorporating OrthoK into one's practice setting can be both profitable and fulfilling, but prior to being a thriving OrthoK practice, there are numerous factors to consider. Although there may be hesitancy when determining how to best proceed, by understanding the business management of an OrthoK practice, many difficulties can be avoided by moving thoughtfully and conscientiously.

Considerations Before Initiating OrthoK at Your Practice

Depending on your clinical background or expertise, OrthoK may be a foreign concept to you and your staff. Unlike standard soft contact lenses or other custom-made specialty lenses, OrthoK involves primarily fitting children using a reverse geometry design that is worn overnight.¹ These key aspects will require the doctor to become trained in proper OrthoK fitting, troubleshooting, follow-up schedules/protocols, and most importantly, safety. There are numerous conferences with wet labs that can train optometrists in these areas. Every company will require eye care providers to complete an online certification to fit their OrthoK designs. Establishing an account and a relationship with an OrthoK manufacturing company is necessary to begin the fitting process. During the fitting process, whether someone is a new or seasoned OrthoK prescriber, lab consultants can be easily reached by phone or email to help with cases that may require assistance.

Choosing a company to work with and a lens design can also require thought, as various laboratories choose the initial OrthoK design differently. Some companies have an in-office fitting set similar to a standard fitting set for many soft lenses. In addition, complementary fit guides provided with these sets help guide a provider in selecting the initial diagnostic lens and help with in-office troubleshooting. Other companies, however, provide empirical or topography-based OrthoK designs, allowing providers to use data gained from previously performed examinations to order a tailor-made design for the patient. The primary benefit of in-office fitting sets is that they allow patients to experience OrthoK before initiating the process, and step-by-step troubleshooting can be performed in-office prior to the initial order. Alternatively, empirical orders allow for early patient-specific customization, tend to have high first-lens success, and are space-savers in-office, as stock lenses are unnecessary.

Specialized equipment may also be required depending on the practice's current patient base. To effectively fit and troubleshoot OrthoK, a corneal topographer is necessary. Although initial fitting and ordering can be achieved with autokeratometry values, additional vital data during the fitting process, such as centration and treatment size, can only be determined and assessed with topographical maps. Secondly, although OrthoK fitting can be performed for older patients not requiring myopia management, virtually all children will require an assessment of myopia progression, which is best achieved by axial length measurements using an optical biometer.3 Fortunately, topographers and biometers can be used for several other patient populations rather than simply for OrthoK patients. In addition, as myopia management care has become more popular, multiple instrument companies are developing "myopia devices" that include autorefraction, corneal topography/ tomography, and axial length measurement capabilities in one device.

Depending on the provider's comfort level, well-trained staff and technicians can perform many tasks. Once an OrthoK company account has been established, initial orders and/or fitting and data acquisition, such as lens over-refraction, manifest refraction, and topography can be delegated to staff. Other elements of OrthoK care that staff can assist with include lens application and removal training and patient education on proper cleaning and care of the lenses.

Implementing an OrthoK Protocol

How you implement OrthoK into your practice may differ depending on your practice setting. For those eye care professionals new to offering myopia management, creating a myopia "protocol" for



Proper documentation is essential to make all families aware of the regulatory nuances.

A New WAVE is Coming!

The newly reimagined user-friendly, yet powerful, WAVE Contact Lens Design Software

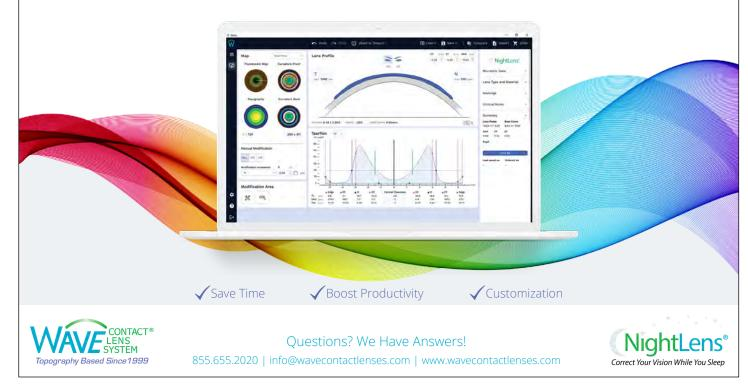

seeing these patients is imperative, especially in a multi-doctor practice, to ensure proper management and monitoring over time.⁴ Aspects to consider from a clinical perspective are how often to assess for progression, what testing should be completed at each visit, which treatment options the office will offer, and other considerations.

From a practice management perspective, because myopia management is not currently covered under vision care insurance, each practice may choose between various methods for charging patients for these services. Some practices may choose to bill annual comprehensive examinations to vision care insurance and charge patients for additional services using an a la carte method. However, because regular follow-up visits are required for OrthoK, many practices may choose to bundle all

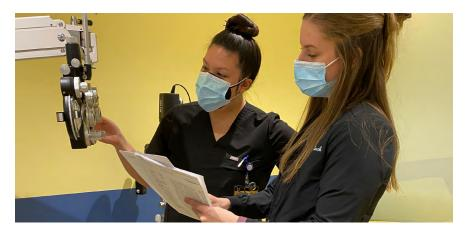

Depending on the provider's comfort level, well-trained staff and technicians can perform many tasks.

management and/or contact lens procedures and imaging services (topography and/or biometry) into a single global fee covering a specific period. For example, for an OrthoK patient, an annual global fee may include:

• initial baseline data acquisition (annual

comprehensive exam)

- OrthoK fitting appointment (whether with an in-office fitting set or once the lens has been ordered)
- one-day, one- to two-week, and onemonth follow-up appointments

ENS

ARE YOU USING AN OLDER ORTHOKERATOLOGY DESIGN AS PART OF YOUR MYOPIA MANAGEMENT PROGRAM?

We invite you to try the latest overnight orthokeratology design, **REMLens**[®], developed for eye care professionals who incorporate these treatments as part of their *myopia management program*, not just orthokeratology.







Vision Shaping Treatment VST*

800.241.9312 | xcelspecialtycontacts.com/remlens

- additional appointments for potential lens changes (lens dispenses/follow-ups)
- six-month myopia progression evaluation

As children are mainly available during late afternoon and evening hours during the week, and on the weekends, if your practice is not open during these hours, it is important to consider whether to expand clinical care to these times. Providers can choose to have myopia management incorporated into their general clinic schedule, or have a separate "myopia management" clinic during the week. Depending on who in your practice is comfortable with examining children, their availability, and patient volume, each office may choose to do this differently.

Effective Communication

Effective patient communication is also vital for all members of the OrthoK-prescribing team, including staff and technicians. Although OrthoK is widely accepted as being efficacious for myopia management, proper explanation of the risks, advantages, and alternatives to the process is critical. In addition, at this time, there are only two myopia management interventions that are FDA approved in the United States. First is the CooperVision MiSight 1 day, a soft contact lens that has been proven to minimize progression of refractive error and axial elongation. The second is Johnson & Johnson Vision's Acuvue Abiliti Overnight Therapeutic Lenses for Myopia Management, which have been approved for myopia management, although they have not been indicated for slowing axial elongation.

Because of these complexities, proper documentation is essential to make all families aware of the regulatory nuances and ensure all questions and concerns are answered and discussed before initiating myopia management treatment. Detailed and thorough informed consent discussion and off-label use agreement forms should be presented to all families prior to initiation of fitting and management.⁴ Information that should be discussed prior and listed on these forms include:

- definition of off-label and explanation of all treatment options
- risks, benefits, and alternatives of treatments offered and that long-term risks

are not known

- outline of fitting and follow-up schedule, including long-term myopia management
- acknowledgment of understanding that controlling the progression of myopia is not guaranteed
- acknowledgment that the parent and/or guardian wish to proceed

An example of an informed consent form available at the following link:

University of California, Berkeley
 College of Optometry, Myopia Control
 Clinic, Informed Consent for Treatment

Final Considerations

Our eye care community continues to learn about the benefits of initiating treatment for all myopic and pre-myopic children with continued research efforts and patient management. OrthoK can provide a fully customized patient experience. Still, regardless of the treatment option chosen, myopia care is a critical and impactful means to offer innovative treatment for our patients and their families.



AZINDA MORROW, OD, FAAO, is an assistant clinical professor at the SUNY College of Optometry/ University Eye Center, and she is responsible for clinical supervision of students and residents in both the Cornea/Contact Lens and Myopia Management clinics. She earned her Doctor of Optometry degree from SUNY Optometry in 2017 and completed her residency in Cornea and Contact Lenses at the Illinois College of Optometry in 2018. In addition to her clinical responsibilities, Dr. Morrow teaches in the contact lens pre-clinical laboratories and engages in clinical research through the Clinical Vision Research Center, where she has been both a principal investigator and sub-investigator on multiple contact lens and myopia control studies. Dr. Morrow is also a fellow of the American Academy of Optometry and a member of the American Optometric Association.

- 1 Wildsoet CF, Chia A, Cho P, et al. IMI Interventions for Controlling Myopia Onset and Progression Report. Invest Ophthalmol Vis Sci. 2019;60:M106–M131. https://doi.org/ 10.1167/iovs.18-25958
- 2 Flitcroft DI. The complex interactions of retinal, optical and environmental factors in myopia aetiology. Prog Retin Eye Res. 2012; 31:622–660.
- 3 Wolffsohn JS, Kollbaum PS, Berntsen DA, et al. IMI Clinical Myopia Control Trials and Instrumentation Report. Invest Ophthalmol Vis Sci. 2019;60:M132– M160. https://doi.org/10.1167/iovs.18-25955
- 4 Gifford KL, Richdale K, Kang P, et al. IMI Clinical Management Guidelines Report. Invest Ophthalmol Vis Sci. 2019;60:M184–M203. https://doi.org/10.1167/ iovs.18-25977

RESOURCES: Everything You Need to Know About Orthokeratology

By Jennifer Harthan, OD, FAAO, FSLS, and Michael Lipson, OD, FAAO, FSLS

o be successful with orthokeratology (OrthoK), practitioners must have a broad understanding of the existing evidence-based literature, current prescribing trends, and updates in diagnostics and lens designs utilized for myopia management. This comprehensive resource guide will enhance the practitioner's knowledge of orthokeratology and myopia management to assist in their clinical practice. Follow the links below to access the vast information available on these topics.

PEER-REVIEWED JOURNALS

These peer-reviewed journals contain evidence-based literature relevant to contact lenses, orthokeratology, myopia management, and clinical research.

- <u>Contact Lens and Anterior Eye</u>
- <u>Cornea</u>
- Eye & Contact Lens
- Investigative Ophthalmology & Vision Science
- JAMA Ophthalmology
- Journal of Cataract and Refractive Surgery
- Journal of Contact Lens Research and Science
- Ophthalmic and Physiological Optics
- Optometry and Vision Science

BOOKS

These books can provide valuable insight into your orthokeratology and myopia management clinical practice.

- <u>Clinical Manual of Contact Lenses 5th Edition</u> (by Edward S. Bennett and Vinita A. Henry)
 - This book covers all modalities of contact lenses, including orthokeratology.
- <u>Contemporary Orthokeratology</u> (by Michael Lipson)
 - This book covers all facets of the practice of orthokeratology.
- Orthokeratology: Principles and Practice (by J. Mountford, D. Ruston, and Trusit Dave)
 - This resource demystifies the subject of orthokeratology and provides practical information for all those interested in the technique.
- The Orthokeratology Handbook (by D. Todd Winkler and Rodger T. Kame)
 - This book provides a step-by-step approach to explaining how to prescribe orthokeratology.

WEBSITES/NEWSLETTERS/BLOGS

Newsletters and blogs highlight relevant topics and research related to orthokeratology and myopia management.

- <u>Review of Myopia Management</u>
- I-site Newsletter
- My Kids Vision
- MyMyopia
- <u>MIVISION</u>
- Myopia Profile
- Orthokeratology News and Research

SOCIAL MEDIA GROUPS

Social media can provide a great way to connect and discuss orthokeratology and myopia management with other practitioners.

- American Academy of Orthokeratology and Myopia Control
- European Academy of Orthokeratology and Myopia Control
- International Academy of Orthokeratology and Myopia Control
- Ortho-K Lens Specialists
- Ortho-K Marketing and Public Awareness
- Orthokeratology Society of Oceania

PROFESSIONAL ORGANIZATIONS AND SOCIETIES

These professional organizations and societies offer resources and continuing education for practitioners. Many have archives of resources and webinars available.

- American Academy of Optometry
- American Optometric Association Contact Lens and Cornea Section
 - Clinical Report: Myopia Management
- <u>American Academy of Orthokeratology and Myopia Control</u>
- Brien Holden Vision Institute
- British Contact Lens Association
- <u>Contact Lens Society of America</u>
- <u>Cornea & Contact Lens Society of Australia</u>
- European Academy of Orthokeratology and Myopia Control
- European Federation of the Contact Lens Industry
- GP Lens Institute
- International Myopia Institute
- Orthokeratology Society of Oceania
- <u>World Council of Optometry</u>
- 56 | OrthoK 2022

CONSULTING ORGANIZATIONS

These organizations provide education and insights for practitioners interested in implementing myopia management and orthokeratology into their practices.

- Hoot Myopia Care
- OK Love Myopia Control Experts
- <u>Treehouse Eyes</u>

SYMPOSIA

These meetings provide education and opportunities to highlight new research and technology. Attendance at these meetings is an excellent way to network between practitioners and industry.

- <u>American Academy of Optometry Annual Meeting</u>
- <u>American Optometric Association Annual Meeting</u>
- Global Specialty Lens Symposium
- Vision By Design

PROFESSIONAL PUBLICATIONS

Professional publications are a great way to learn about orthokeratology and myopia management from key opinion leaders.

- <u>Review of Myopia Management</u>
- Orthokeratology in Practice Contact Lens Spectrum
- <u>Review of Cornea & Contact Lens</u>
- <u>Review of Optometric Business</u>
- <u>Review of Optometry</u>

PROFESSIONAL PODCASTS

Podcasts present relevant information and updates regarding orthokeratology and myopia management in an innovative conversational format.

- The Corrected View: An Ortho-K and Myopia Control Podcast (AAOMC)
- The Knowns & Unknowns of Myopia Management (AAOMC)
- <u>The Myopia Podcast</u>
- The Myopia Exchange
- The Bright Eyes Podcast: Advice for Healthy Vision of All Ages

DIAGNOSTICS

	Company	Device
	Alcon	EH290 Eye Map
	Bausch and Lomb	<u>Orbscan</u>
	EasyScan USA	Cassini Total Corneal Astigmatism
	Medmont	Meridia and E300
	Nidek	OPD-Scan III
	Oculus	Pentacam AXL*
	Oculus	<u>Myopia Master</u>
Tanaanahu	Oculus	Oculus EasyGraph
Topography	Optikon	Keratron
	Optikon	Scout Keratron [#]
	Тотеу	TMS-4N
	Торсоп	<u>Aladdin M*</u>
	Торсоп	<u>CA-800</u>
	Тгасеу	iTrace*
	Visionix	Visionix VX120/130*
	Zeiss	<u>Atlas 9000</u>
	Oculus	Pentacam HR*
Tomography	Oculus	Pentacam AXL*
	Ziemer Group	<u>Galilei G6*</u>
	Haag-Streit	Lenstar/Lenstar Myopia
	Oculus	Pentacam AXL
	Oculus	<u>Myopia Master</u>
Piometry	Торсоп	<u>Aladdin</u>
Biometry	Topcon	МҮАН
	Visionix	Visionix VX120/130*
	Zeiss	<u>IOLMaster</u>
	Ziemer Group	<u>Galilei G6*</u>

*combination #no longer available

Having the proper diagnostic tests in your office to successfully manage myopia is vital. Assessing the cornea's curvature, shape, and elevation is essential for orthokeratology design selection. Measuring refractive error and axial length is critical before and during treatment to monitor progression.

- Topography
 - Corneal topography characterizes the shape of the cornea. Most corneal topography devices use Placido ring analysis for the tear film to capture anterior corneal curvature measurements.
- Tomography
 - Corneal tomography provides three-dimensional imaging of the anterior and posterior corneal surfaces along with corneal thickness distribution. Corneal tomography is beneficial for the diagnosis and monitoring of disease progression.
- Biometry (axial length)
 - Measuring axial length is essential to determine the associated risk of pathology, predict the risk of myopia development, and evaluate the effectiveness of myopia management treatment. This is one of the most important devices to have for orthokeratology practice.

ORTHOKERATOLOGY MANUFACTURING LABORATORIES

Each orthokeratology design offers unique features. Choosing a manufacturing laboratory is based on practitioner preference. The manufacturing laboratory is a partner invested in the success of your practice and patients. Consultants are essential to the orthokeratology process and offer years of experience to aid fitting and troubleshooting. Many have created resource libraries complete with webinars and instructional videos for patients and practitioners.

- ABB Optical Group
- Acculens
- <u>Art Optical Contact Lens</u>
- Advanced Vision Technologies
- Bausch + Lomb
- <u>Blanchard</u>
- Contamac
- <u>Contex</u>
- <u>CooperVision Specialty EyeCare</u>
- Essilor Custom Contact Lens Specialists
- Euclid

- <u>Eyespace/Custom Craft</u>
- GP Specialists
- Johnson & Johnson Vision
- Metro Optics
- Menicon
- Paragon
- Precision Technology Services
- TruForm Optics
- WAVE
- X-Cel Specialty Contacts

SPONSORS

LEAD SPONSOR



CooperVision[®] Specialty EyeCare

COOPERVISION



coopervisionspecialtyeyecare.com

800-528-8279 (USA and Canada)

SUPPORTING SPONSOR



WAVE CONTACT LENS

wavecontactlenses.com

0 855-655-2020

SUPPORTING SPONSOR



XCEL SPECIALTY CONTACT

xcelspecialtycontacts.com

800-241-9312

SIGNATURE SPONSOR



SIGNATURE SPONSOR



CARECREDIT

- carecredit.com
- 800-859-9975 (press 1, then 6)

SIGNATURE SPONSOR



PROFESSIONAL ORGANIZATIONS

Review of Myopia Management would like to thank the following organizations for endorsing OrthoK 2022: The Orthokeratology Education Initiative.

AMERICAN ACADEMY OF ORTHOKERATOLOGY AND MYOPIA CONTROL

The American Academy of Orthokeratology and Myopia Control strives to present an open forum allowing members to learn and interact with other members and find a safe environment absent of the interests or agendas of any one person, group, or company.

Through workshops, courses, and fellowship programs, the AAOMC allows members to grow in competence and demonstrate this ability to their peers and the public. Through innovations, the AAOMC forwards the science of orthokeratology and myopia control.

The AAOMC (formerly the OAA) was founded in 2002 by a group of concerned educators, researchers, and clinicians based in the United States. The organization has grown in scope since its formation at the first Global Orthokeratology Symposium. In the last two decades, with the launch of the fellowship program and the landmark Vision By Design education symposia, the academy has completed one part of its mission in educating the eye care community and the public about orthokeratology. Membership in the AAOMC is open to any licensed professional who has an interest in the specialty of orthokeratology and myopia control. This includes: doctors of optometry and ophthalmology, opticians, researchers, educators, and students.

THE GAS PERMEABLE LENS INSTITUTE

The Gas Permeable Lens Institute (GPLI) is a 501(c)(3) non-profit organization dedicated to providing eye care professionals and students with unbiased educational and practice-building resources and programs pertaining to GP and custom soft contact lenses.

Since 1985, the Institute has been nationally recognized by leaders in the contact lens profession and education system, providing focused webinars, clinical programs, hands-on workshops, innovative online resources, and more. In 2022-23, the GPLI will be introducing a series of comprehensive modules to help the novice fitter feel comfortable in evaluating and fitting GP lenses, membership programs for eye care professionals and students, and an expansion of corneal and scleral workshops for optometry students. GPLI helps students, residents, and eye care professionals gain the experience they need to provide patients with the advantages of GP and custom soft lenses.







CORNEA & CONTACT LENS SOCIETY OF AUSTRALIA



Originally founded as the Contact Lens Society of Australia (CLSA) in 1962, the CLSA's goal was to improve the standard of prescribing and fitting of contact lenses in Australia.

As the scope of optometry and eye health care expanded, in 2008 the CLSA became the <u>Cornea & Contact Lens</u> <u>Society of Australia</u> (CCLSA), reflecting the broader interests and skills of members, including optometrists, ophthalmologists, academics, researchers, students, registrars, and industry.

The CCLSA continues to evolve in order to remain relevant, vibrant, and dynamic.

From humble beginnings, the CCLSA today has a solid and expanding membership network and counts among its members some of the leading eye care professionals in the field.

CCLSA continues to promote education, research, professional development, and networking. At the leading edge of innovative methods of sharing, mentoring, and learning, the CCLSA demonstrated a rapid COVID-19 response and roll-out of webinars, position statements, business support, face mask access, and special offers.

The CCLSA has provided over \$AU650,000 in research awards since 1973 and continues with multiple annual awards.

The CCLSA is unique in Australia by including ophthalmology, optometry, and industry in its membership and by offering free membership to students and reduced fees for part-time/non-practicing members and recent graduates.

The CCLSA is a friendly and collegial organization: A place for like-minded experts in the field and novices alike to receive and share the very best education in contact lenses, vision correction, and eye care management, including the ocular surface, anterior eye, and therapeutics, in order to grow, network, and continue to elevate individual and collective skills in patient care.

INTERNATIONAL ACADEMY OF ORTHOKERATOLOGY & MYOPIA CONTROL



International Academy of Orthokeratology and Myopia Control

The International Academy of Orthokeratology & Myopia Control

(IAOMC) was founded in 2011 at the first international congress of

the organization in Orlando, Fla. This completed the goal of uniting the world under one umbrella first conceived in 2002 at the first Global Orthokeratology Symposium in Toronto, Canada. The principal leadership at the time, representing America (Cary Herzberg, OD, American Academy of Orthokeratology & Myopia Control), China (Peiying Xie, MD, International Academy of Orthokeratology Asia), and Europe (Marino Formenti, OD, European Orthokeratology Academy), formed the three pillars of the organization. Over time, the organization has grown to seven sections (ALOCM Latin America, AOC-AOMC SE Asia, BIPOK India, OSO Australia/New Zealand). Today, the IAOMC has over 10,000 ophthalmologist and optometrist members worldwide. Among its many notable accomplishments are yearly annual meetings hosted by each section on a rotational basis and the first protocols adopted for orthokeratology/myopia management.